

# SINGLE MISSING TOOTH REPLACED WITH IMPLANT

**Lost One Front Tooth (Patient is a Lung Surgeon)  
Replaced Single tooth. Done in 1988**



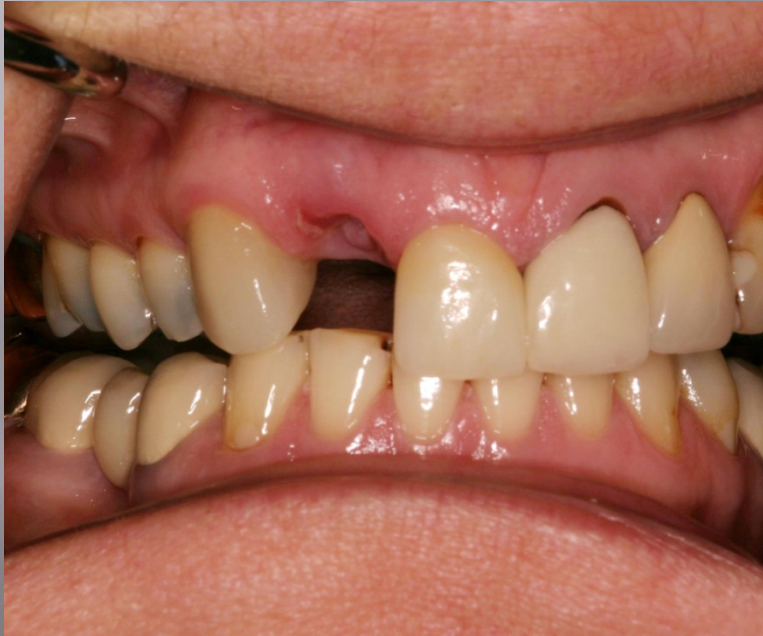

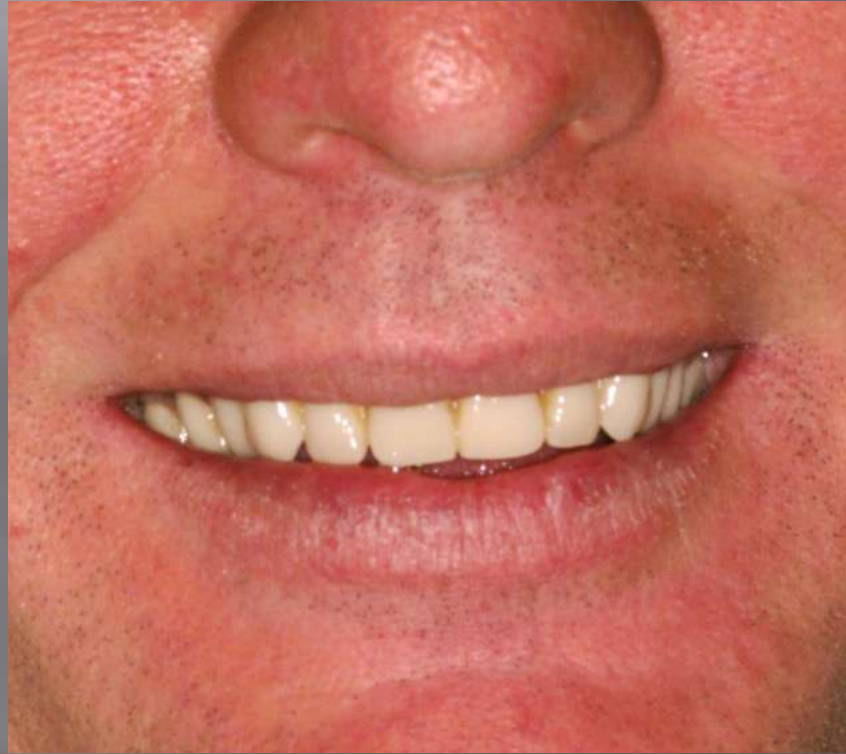

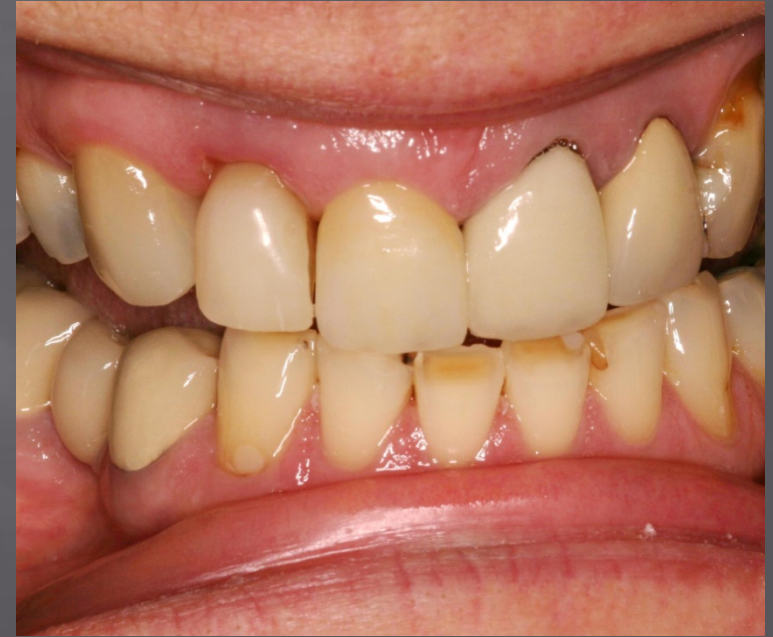

# Single Tooth Implant (Tooth Lost in a Crane accident at Work 2005)





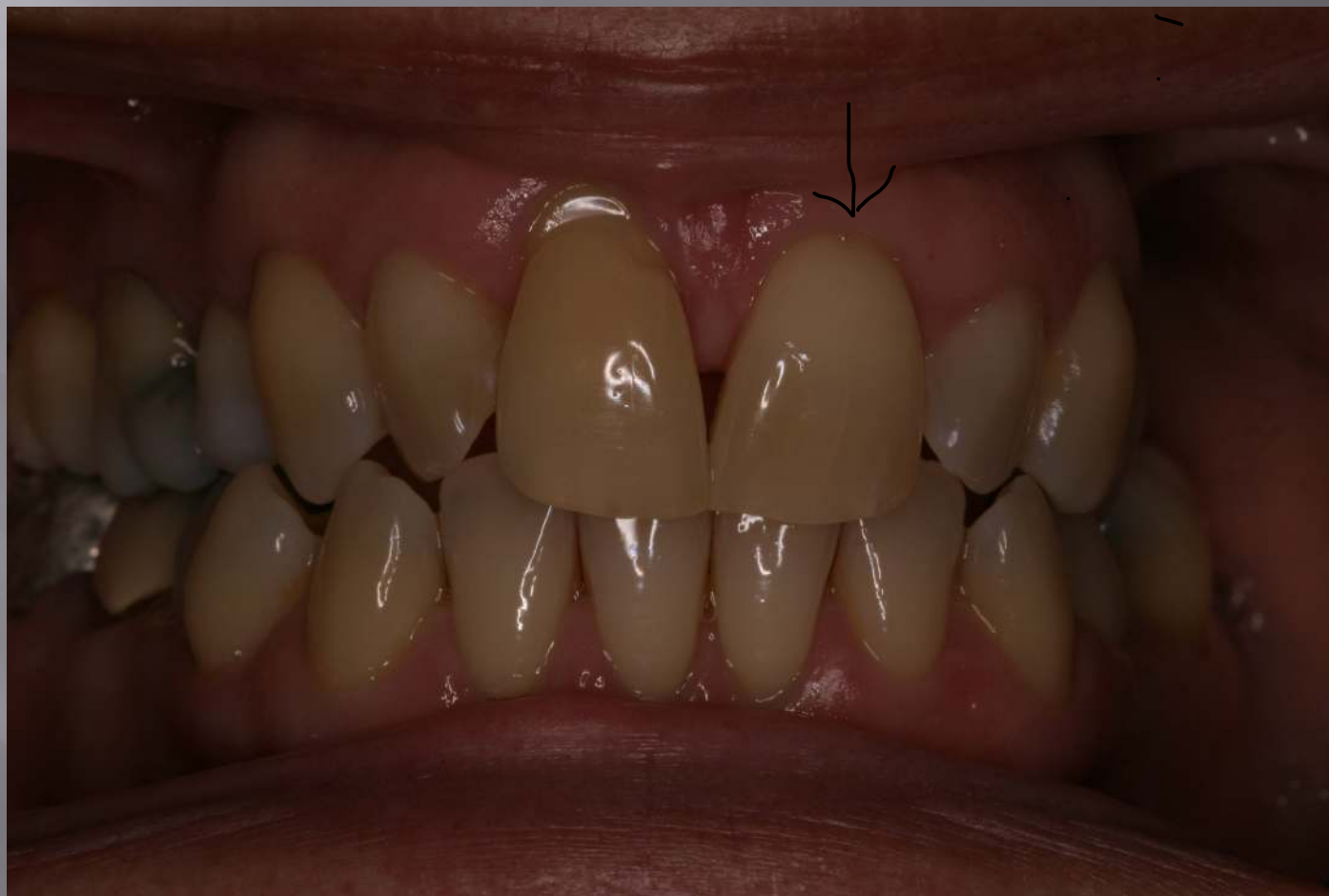

# Single Molar Tooth Replaced with Implant VS Bridge Saving Two Natural Teeth from Grinding (2001)

▣ X-Ray with Implant In Place

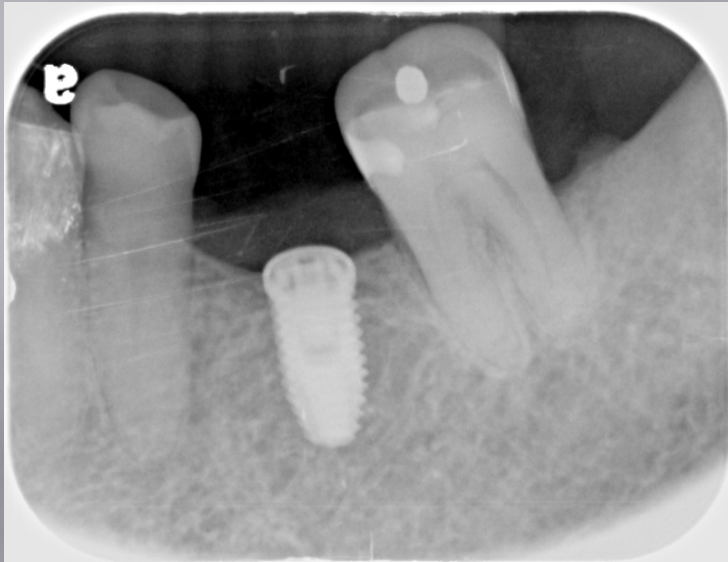

▣ X-Ray After The Crown is in Place





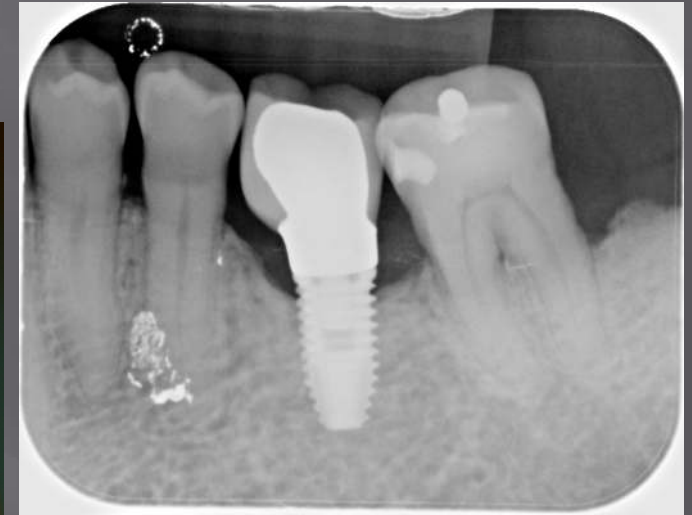

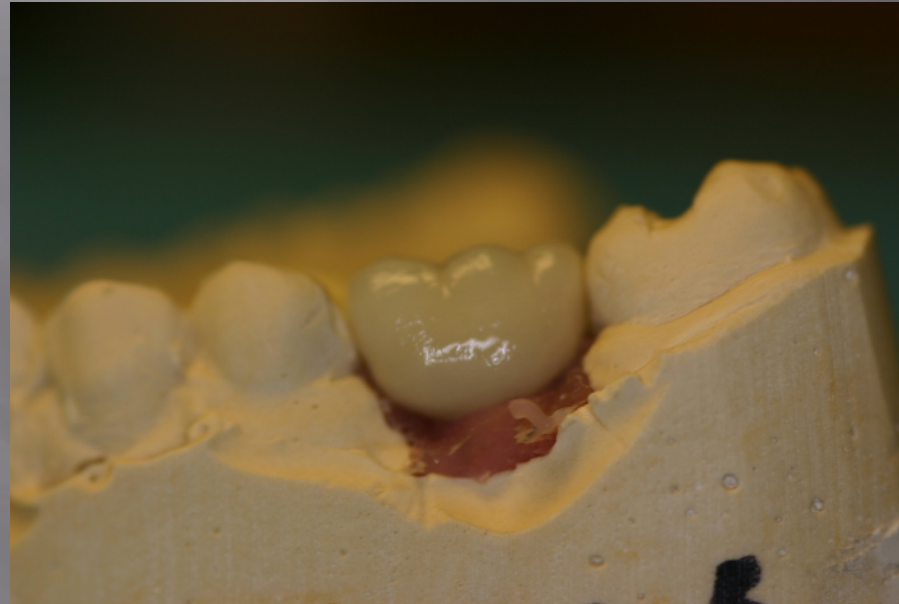

# One Back Single Tooth Replaced with Implants Has Been In Function Since 2000



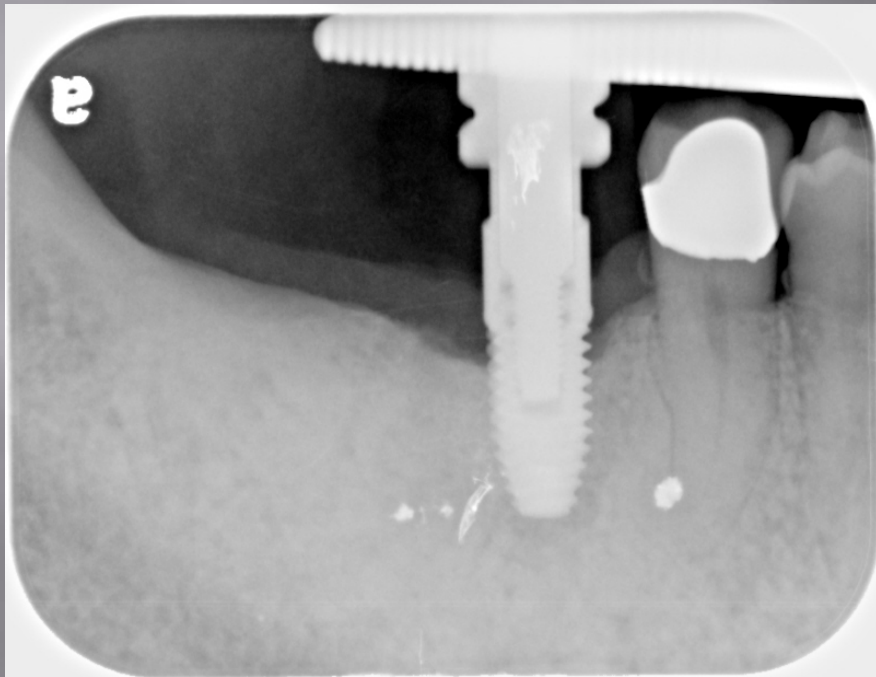

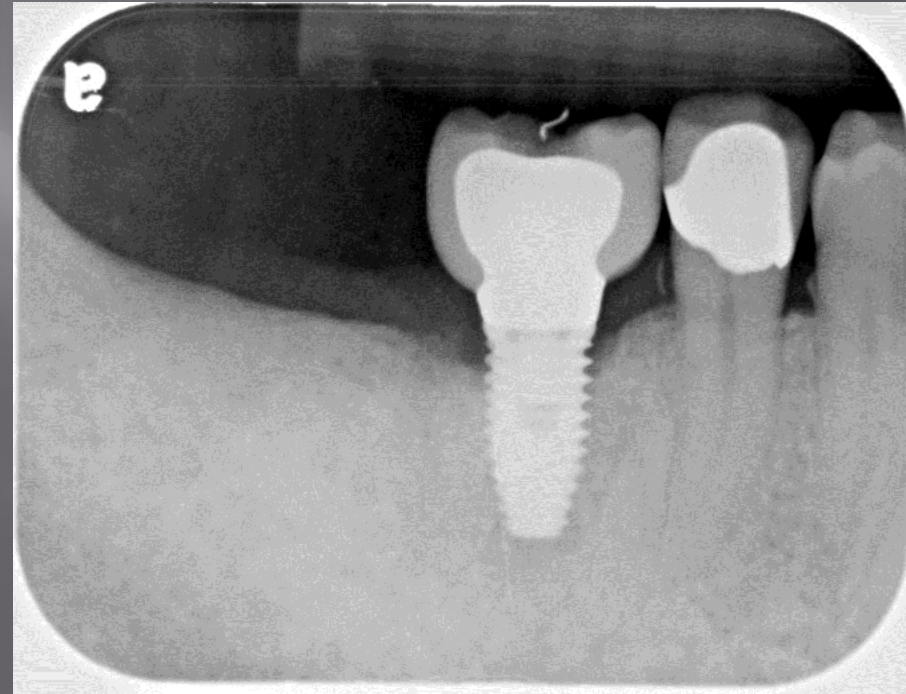

# **MULTIPLE TEETH MISSING REPLACED WITH IMPLANTS**

# Two Back Teeth Replaced with Implants Permanently with Fixed Crowns On Implants

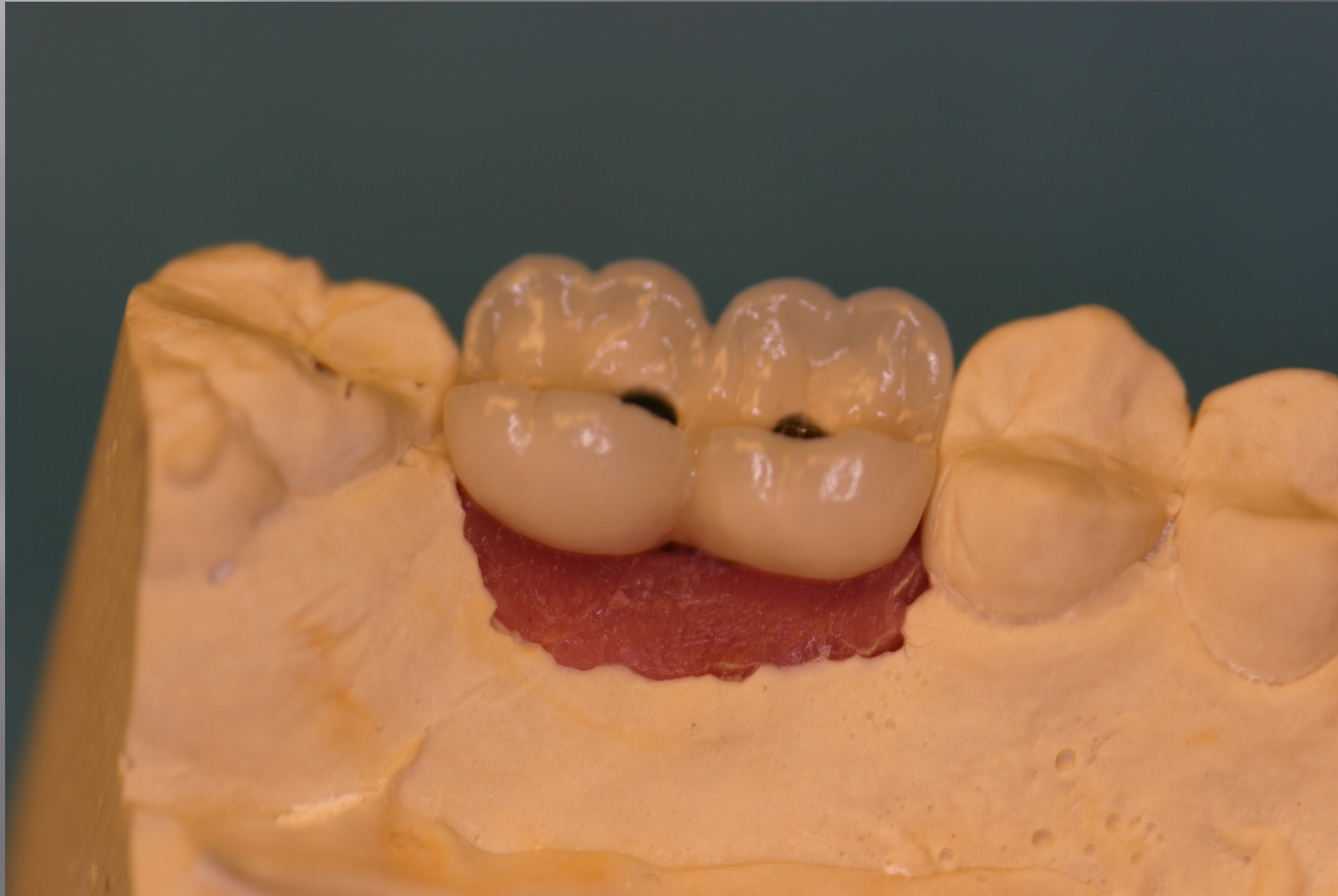

# Two Missing Teeth Restored with Implants



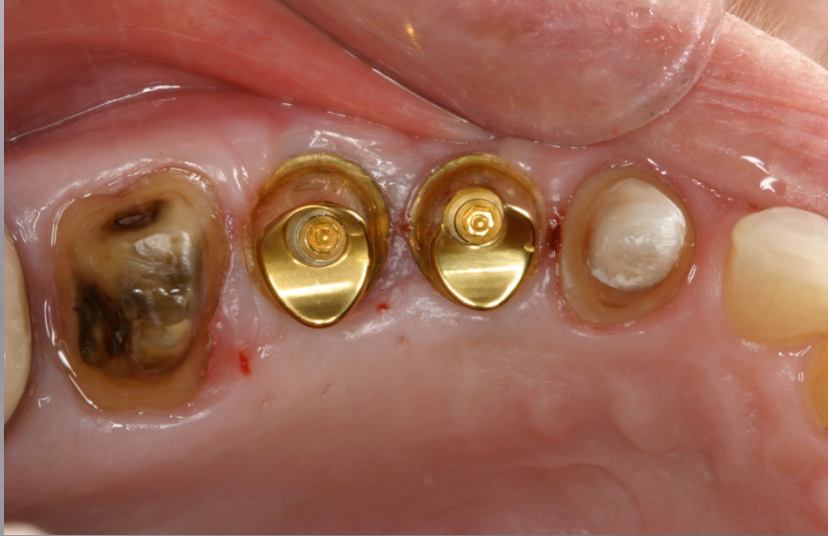

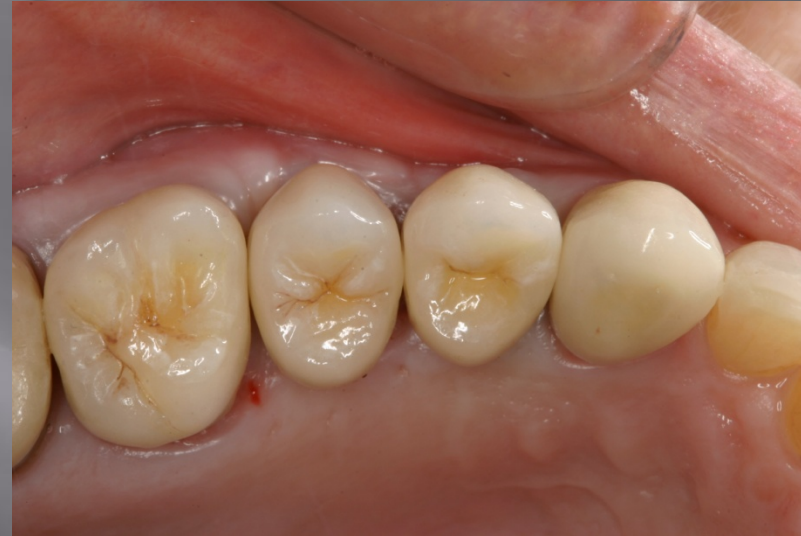

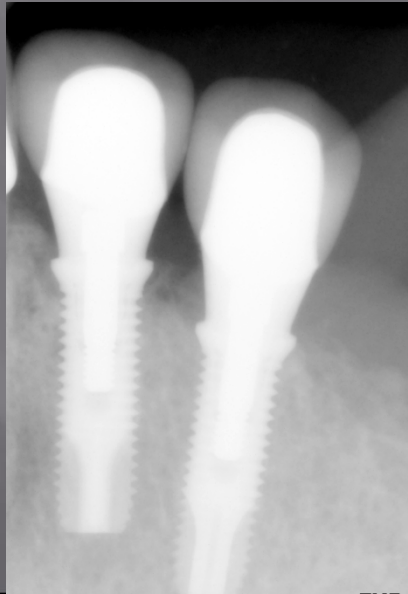

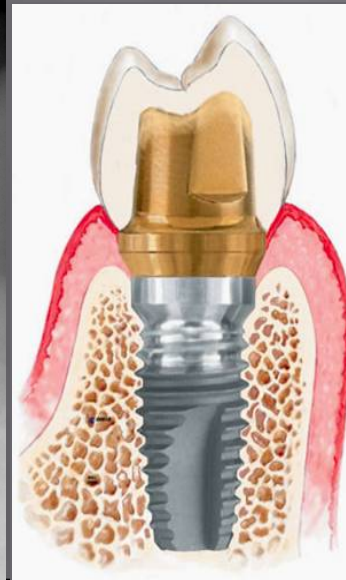

# All Back Missing Teeth Replaced with Fixed Implant Bridges (Patient was 80 Years Young)



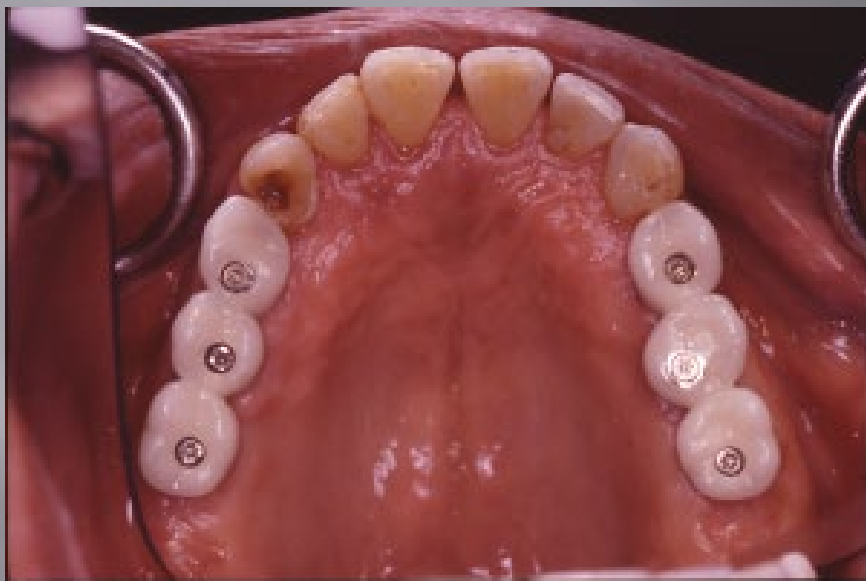

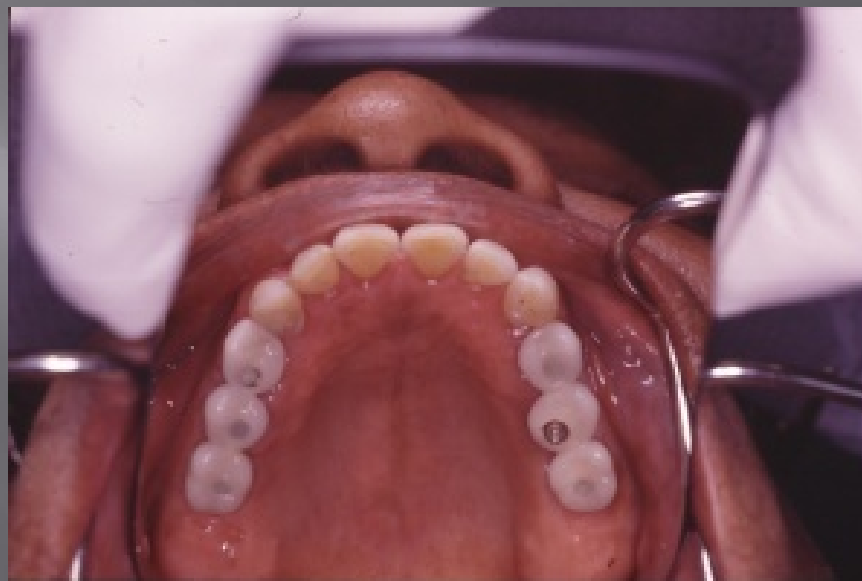

**Upper and Lower back teeth done in 1984**







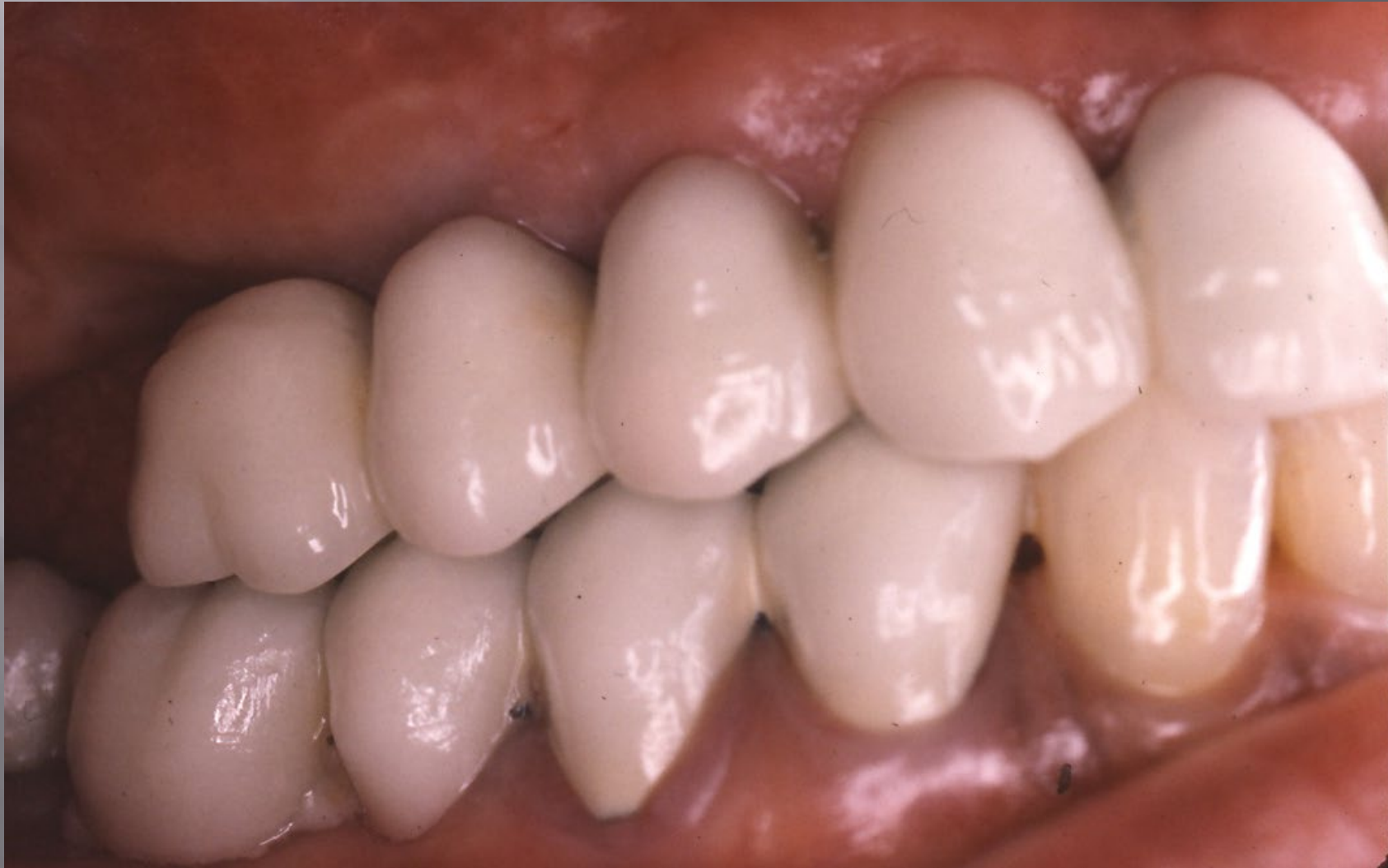

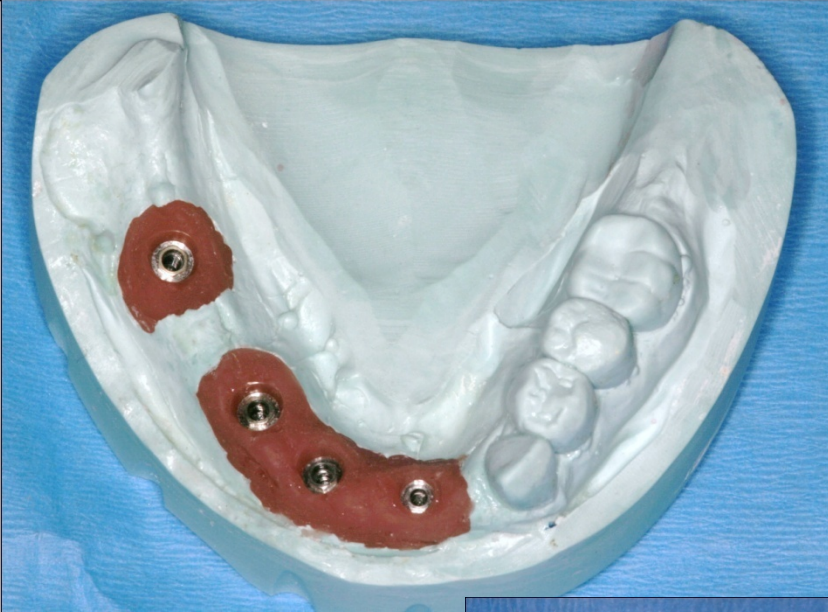

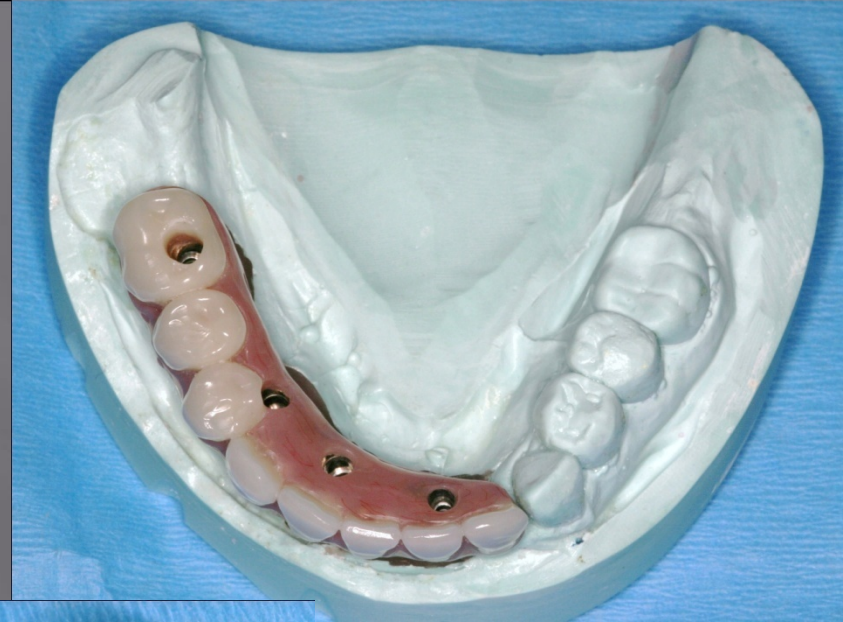

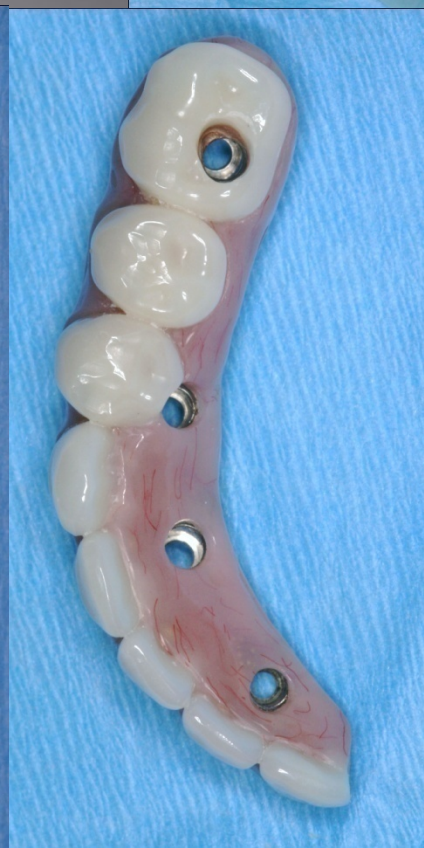

# **Teeth and Quality of Life Restored After Accident**

# Accident in Shopping Mall

## Front SIX Teeth Replaced with Implants 2001

- ▣ Middle Age Female with Four Implants In
- ▣ Place to Replace Six Missing Teeth
- ▣ Pride, Smile, Confidence, Full Function & Teeth Restored with Fixed Implant Bridge





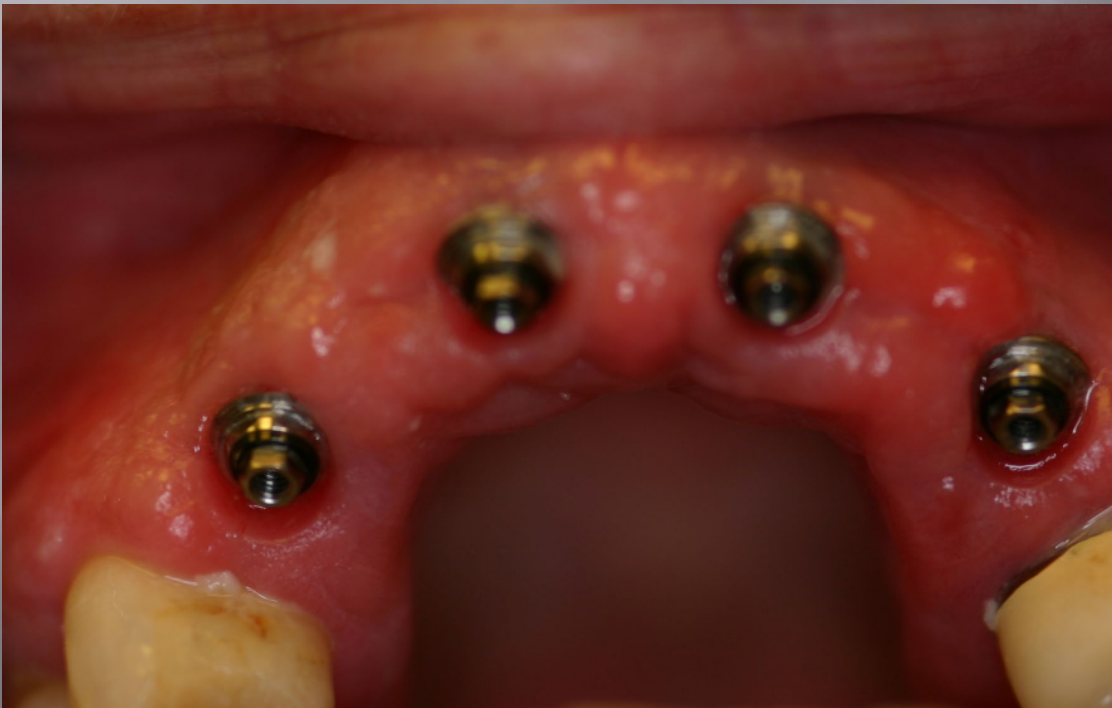

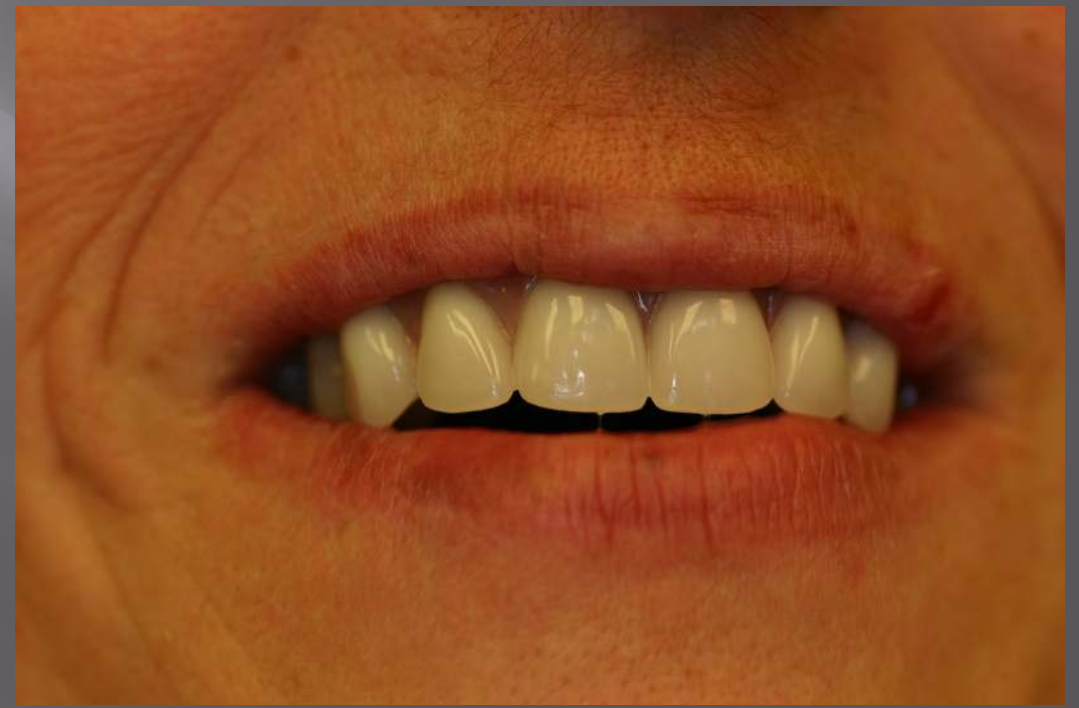

# **Lost Front Teeth While Playing with Grandchildren Replaced with TWO Implants (1999)**



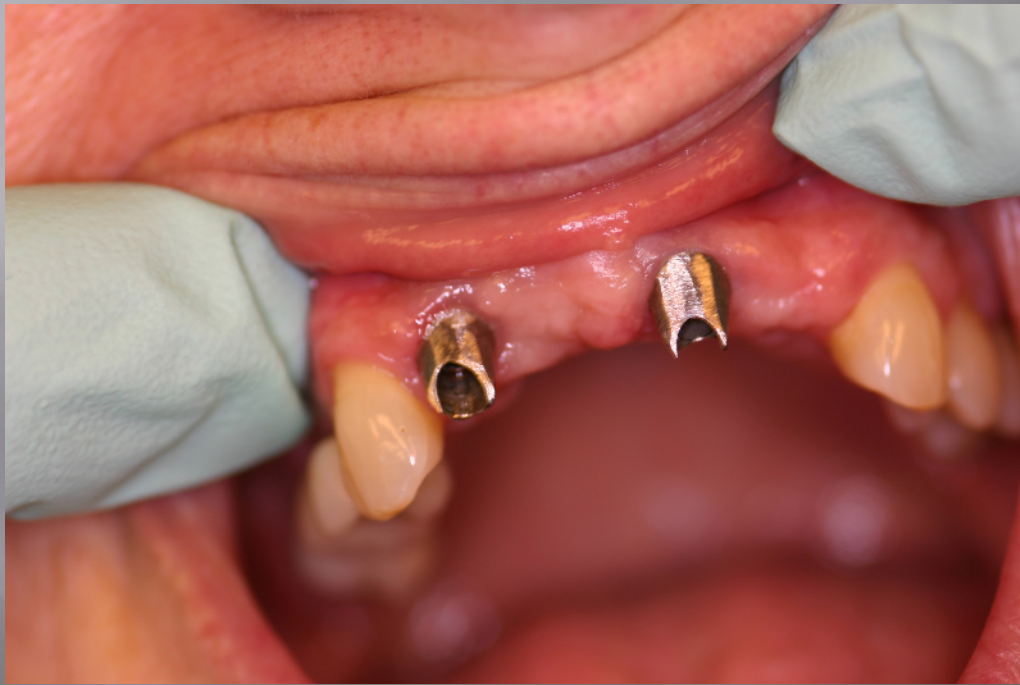

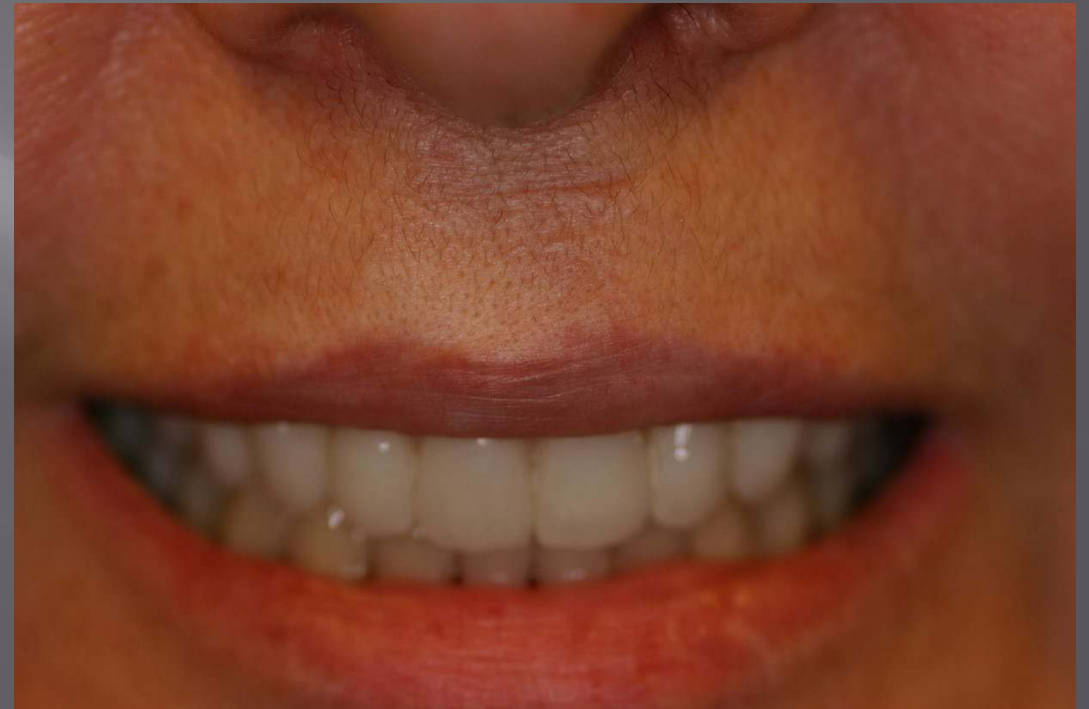

# Four Front Teeth Knocked out in Accident at the Hospital (NURSE)

Right after Surgery and Teeth in place  
Done in 1998





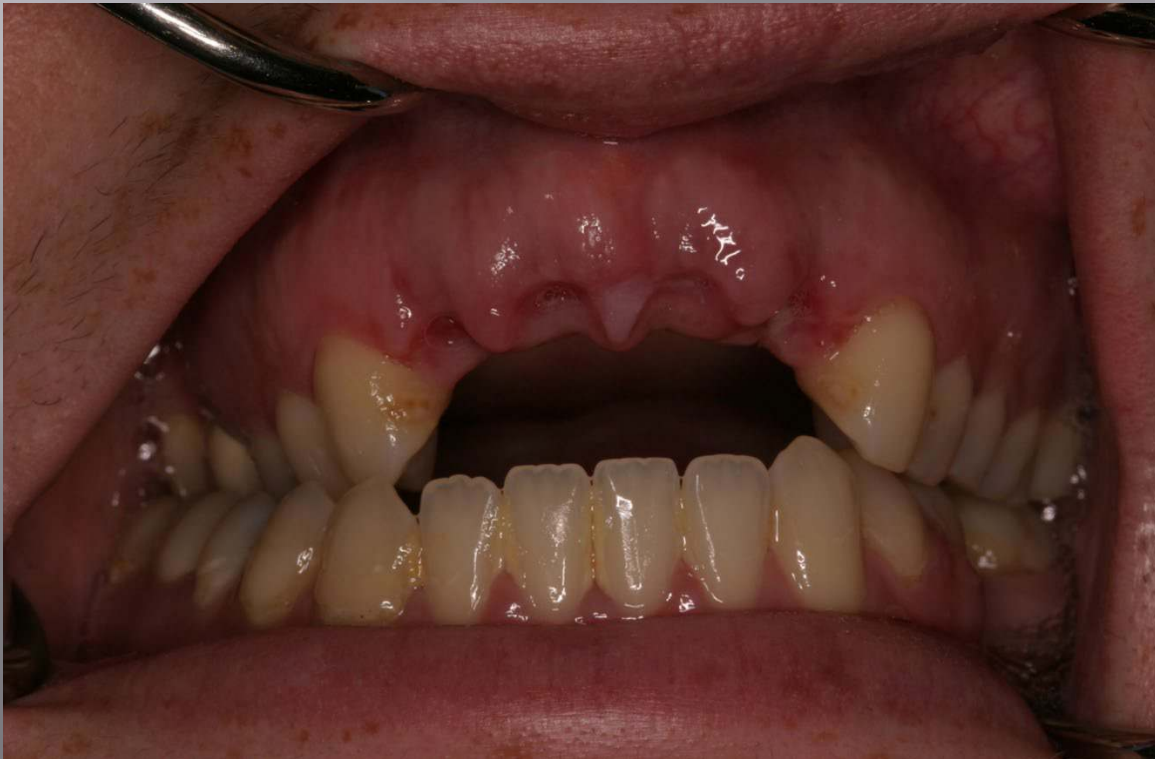

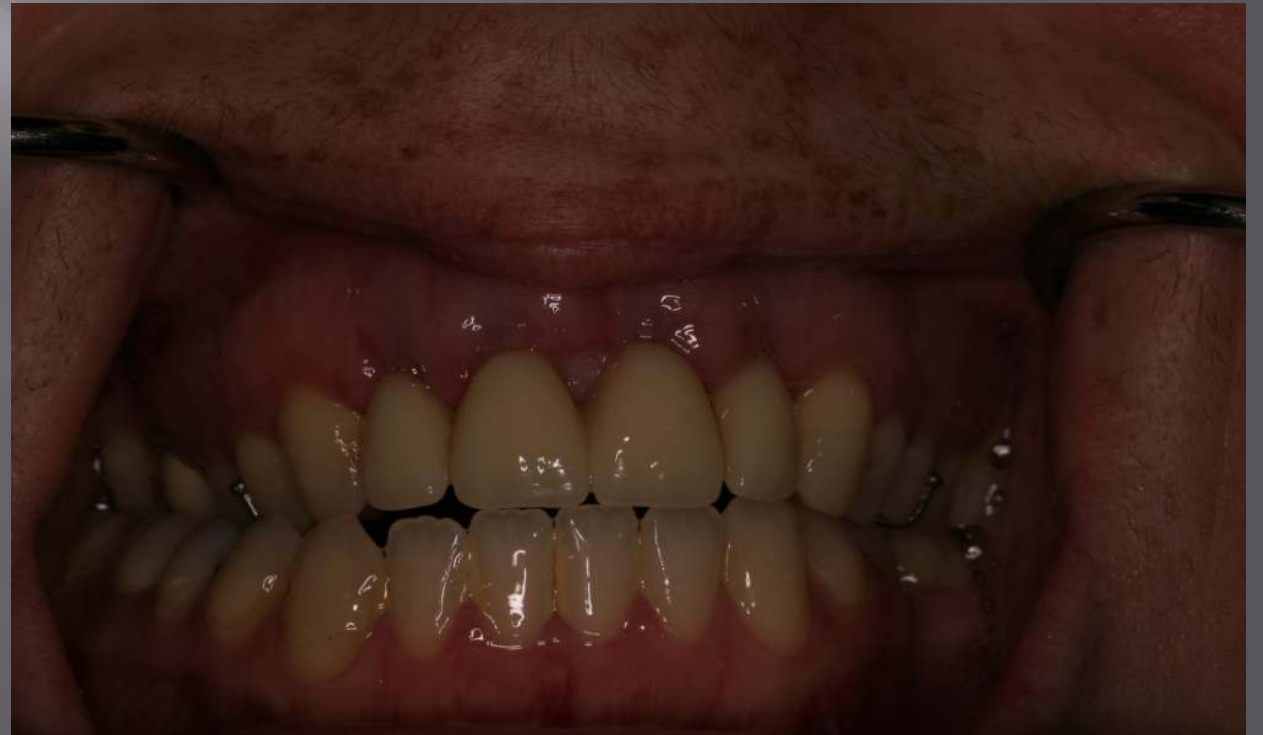

# 18-Year-Old Accident In School Done in 1990





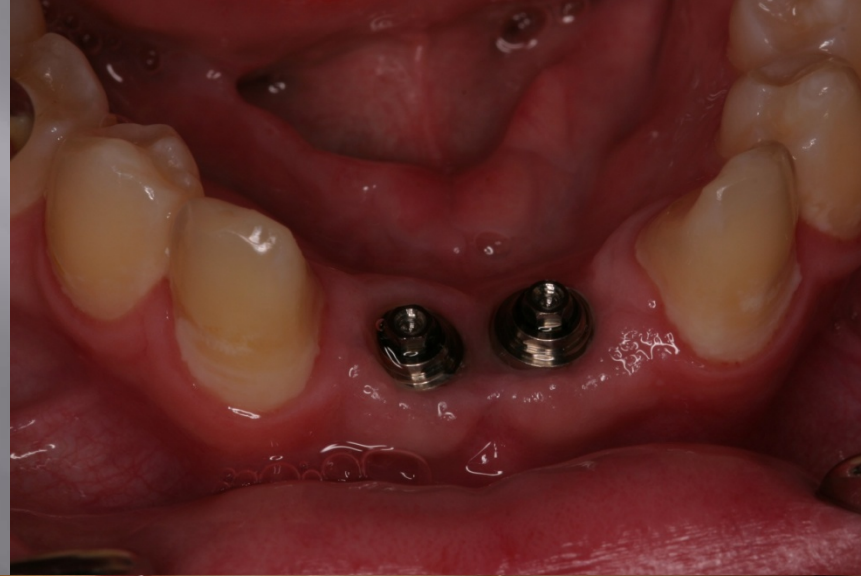

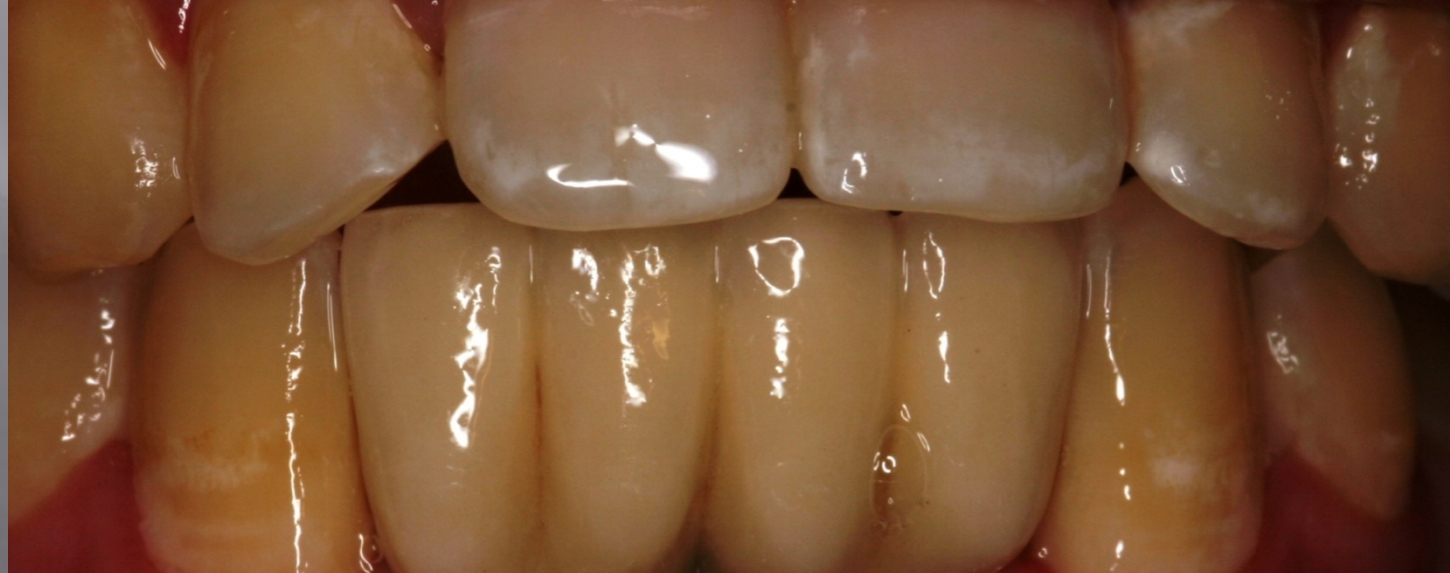

**Very Young Girl in Train Accident. Done in 1989  
Won Award in International Implant Competition  
By Nobel Bio Care**



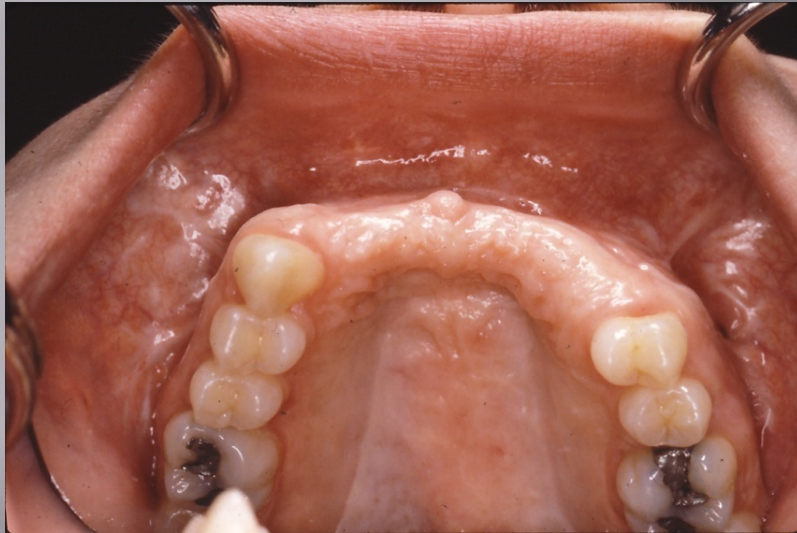

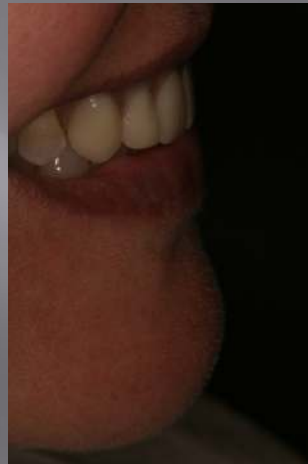

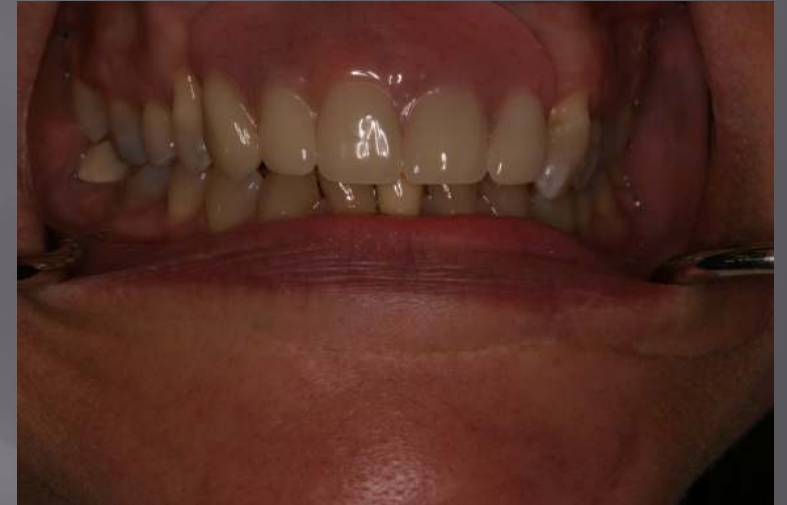

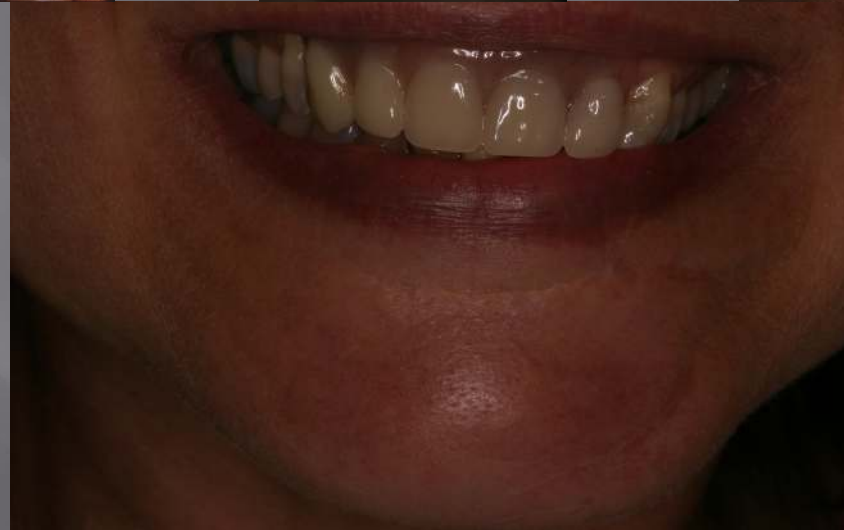

**ALL TEETH ARE MISSING REPLACED  
WITH PERMANENT FIXED IMPLANT  
BRIDGES (HYBRID)**

# Change of Quality of Life and Self Confidence





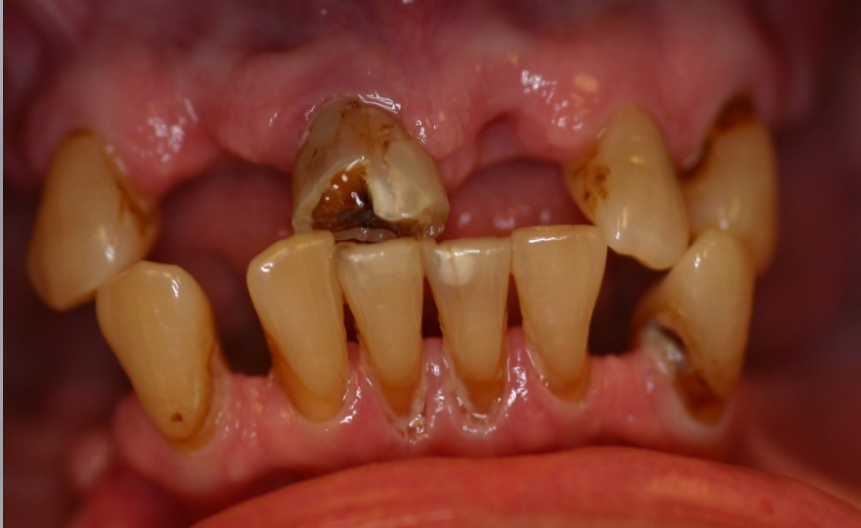

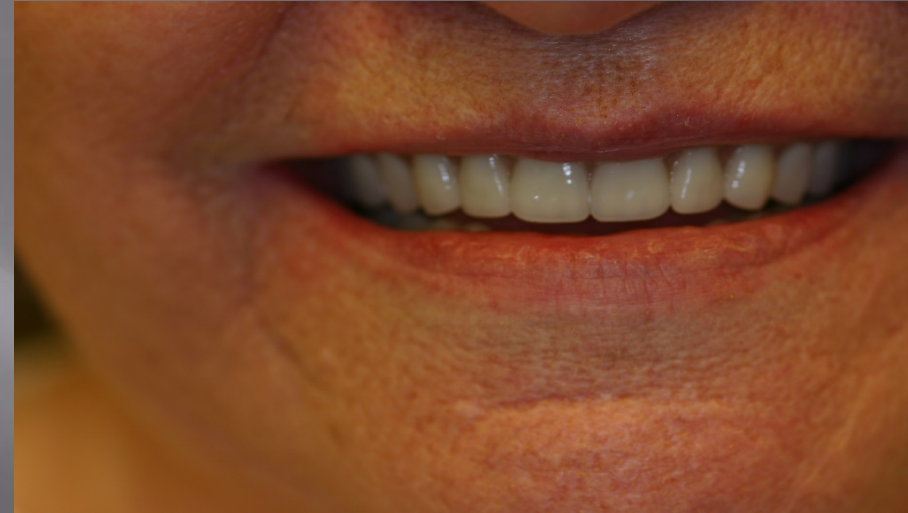

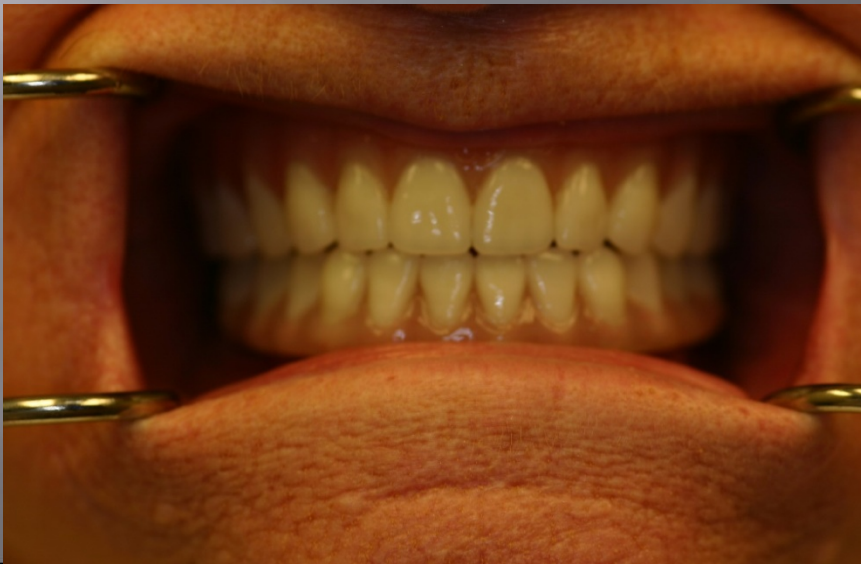

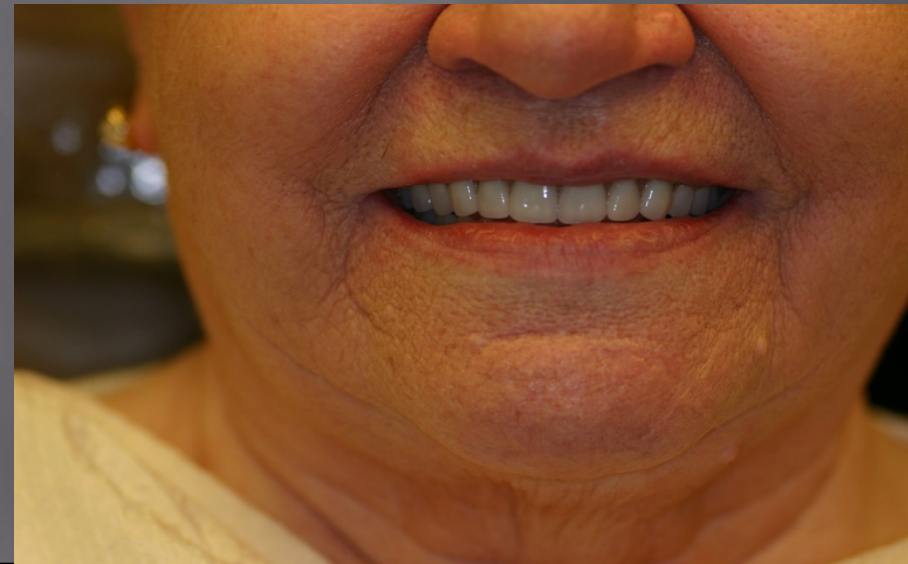

**Beautiful & Healthy Transformation  
This Patient Got His Quality of Life Back**



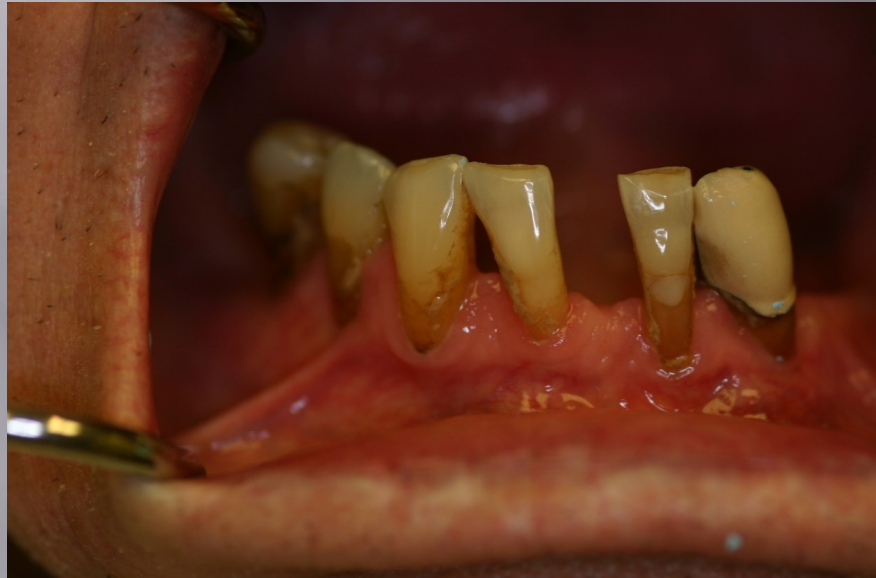

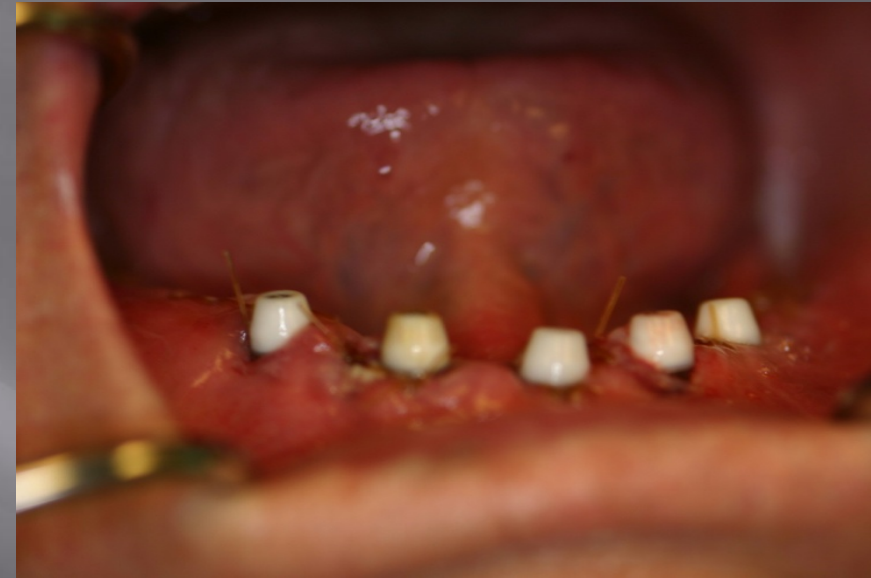

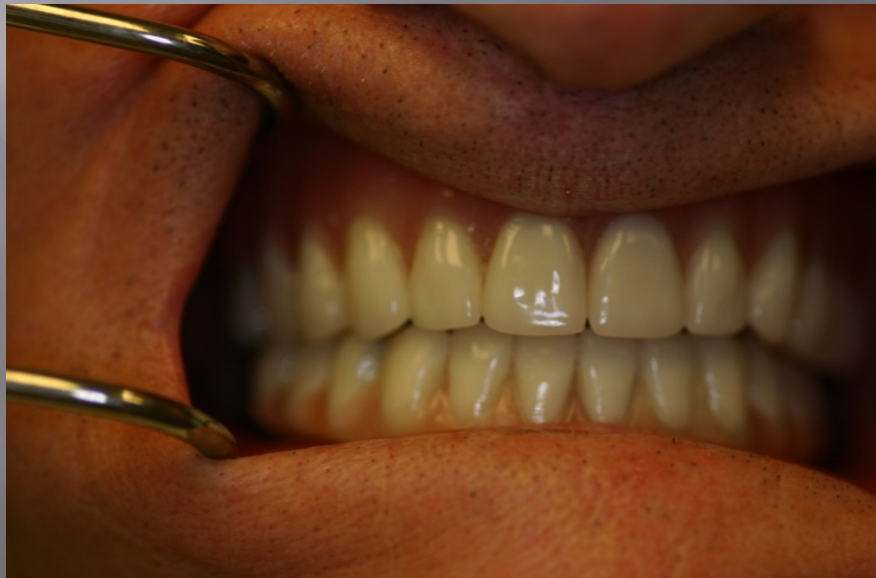

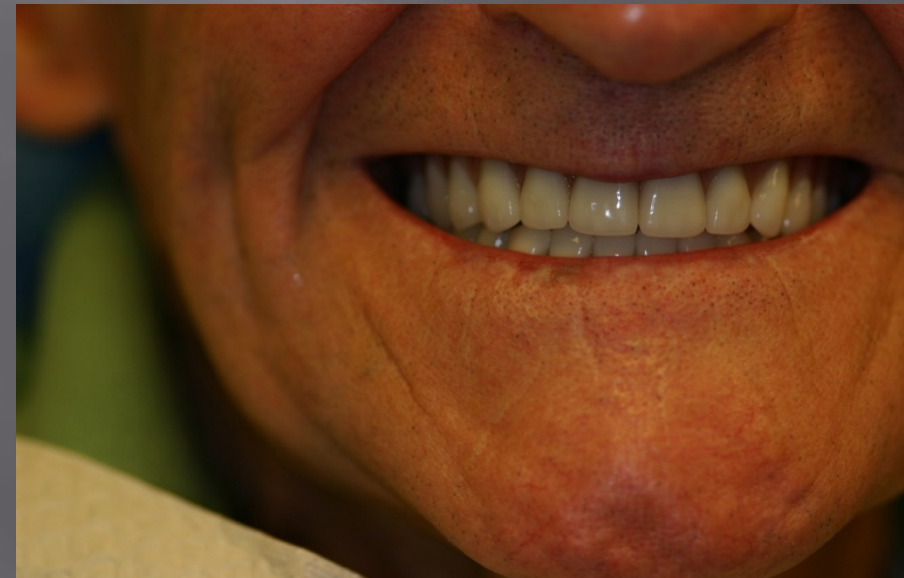

# NO Teeth to Full PERMANENT Replacement





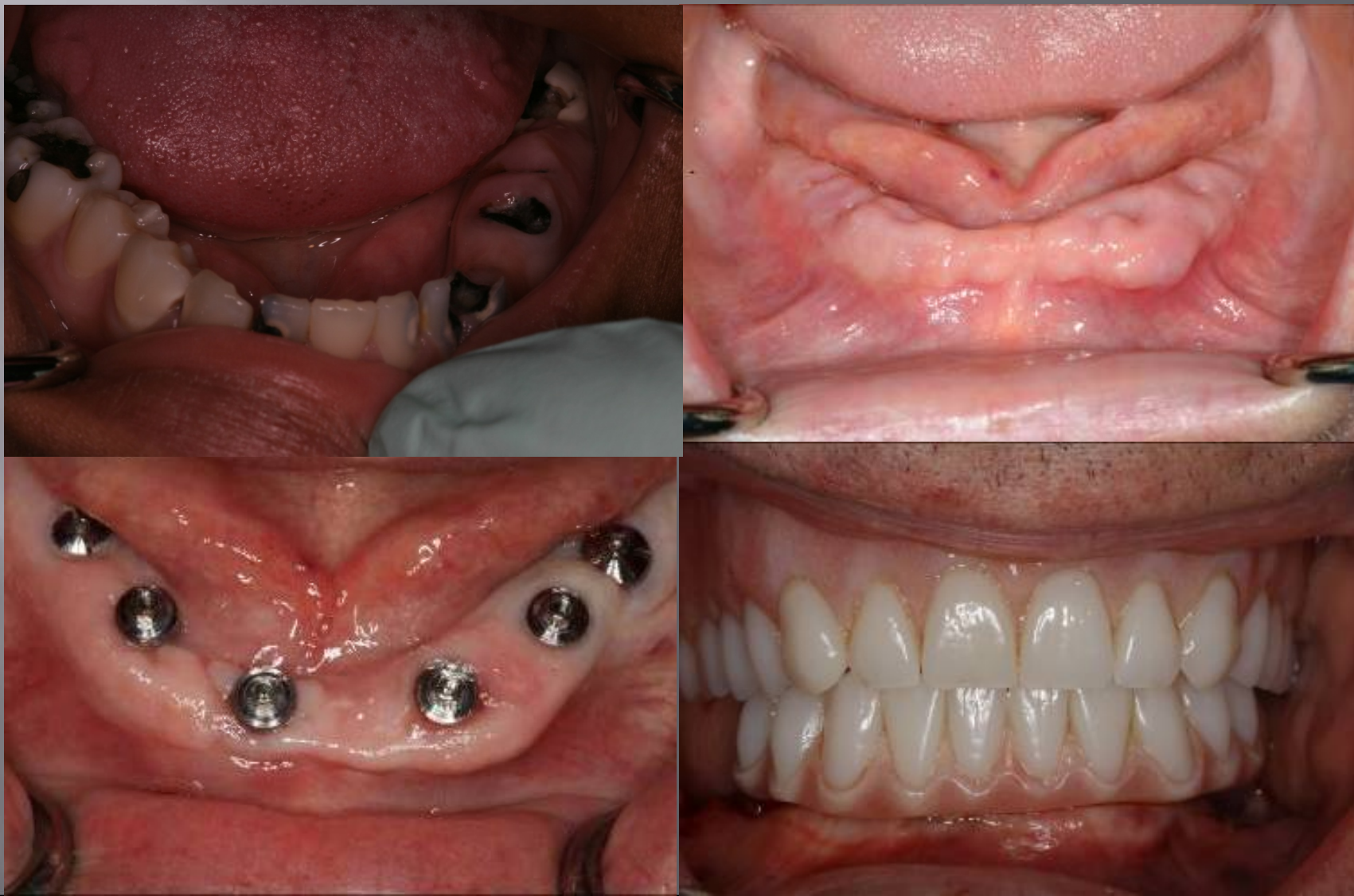

# Transformation

PARTIAL & BAD TEETH  
UNHEALTHY AS WELL

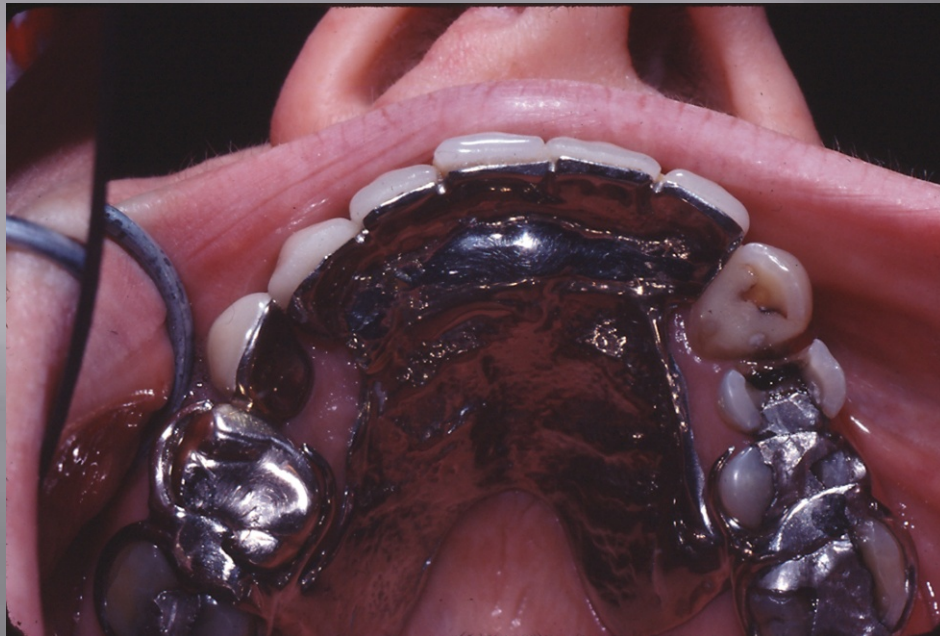

IMPLANT BRIDGE  
HEALTHY & BEAUTIFUL





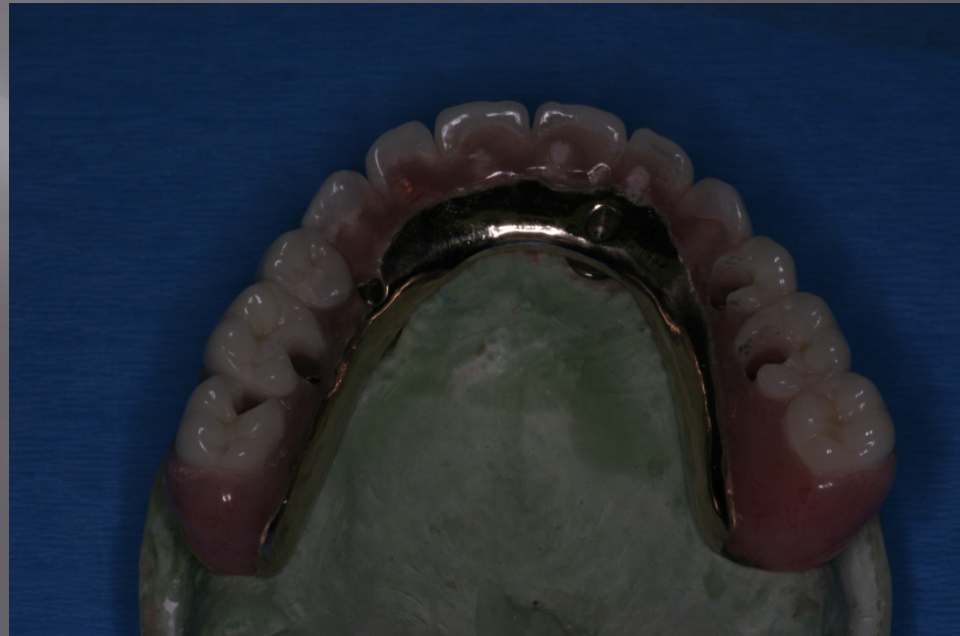

# Upper and Lower Fixed Bridges on Implants (2006)



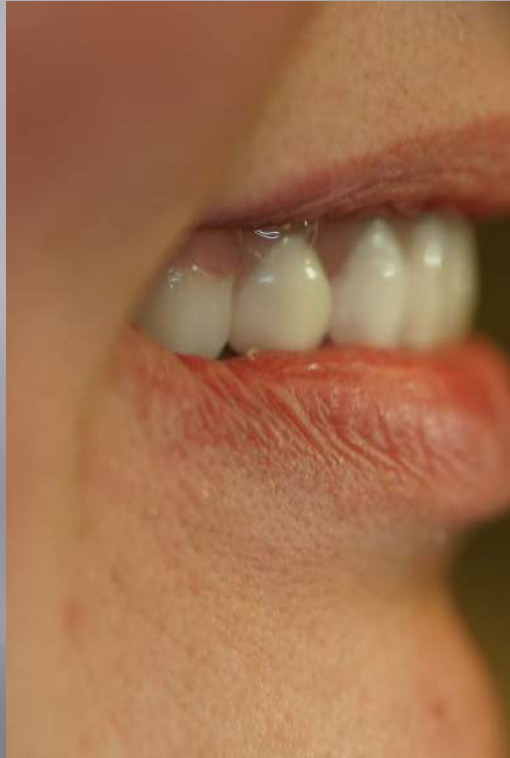

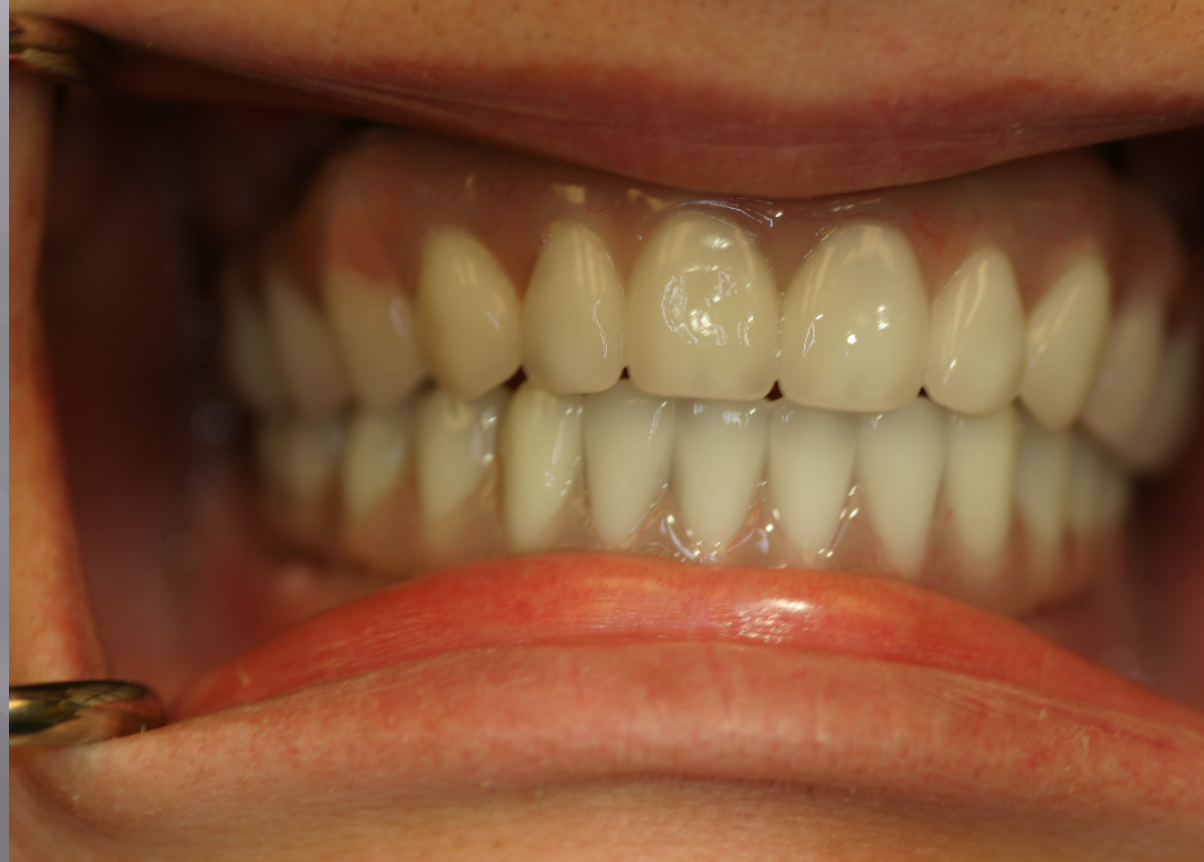

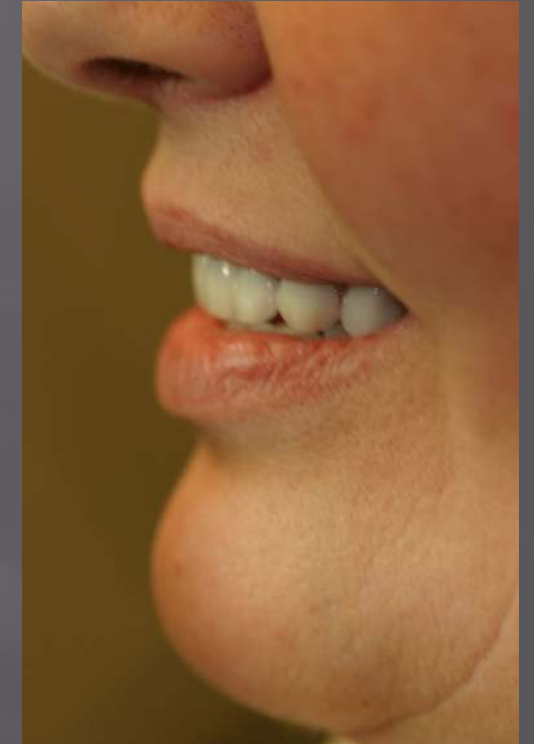

## Difference in Permanent Fixed Implants VS Removable Dentures





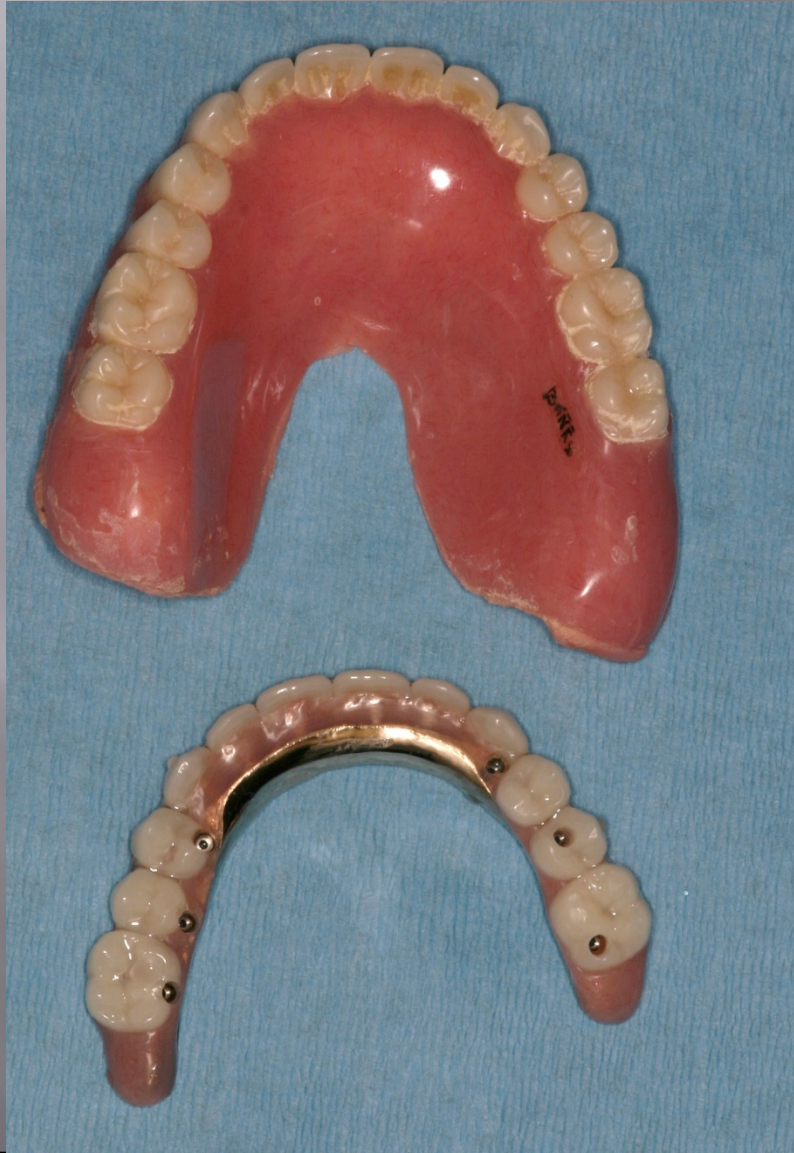

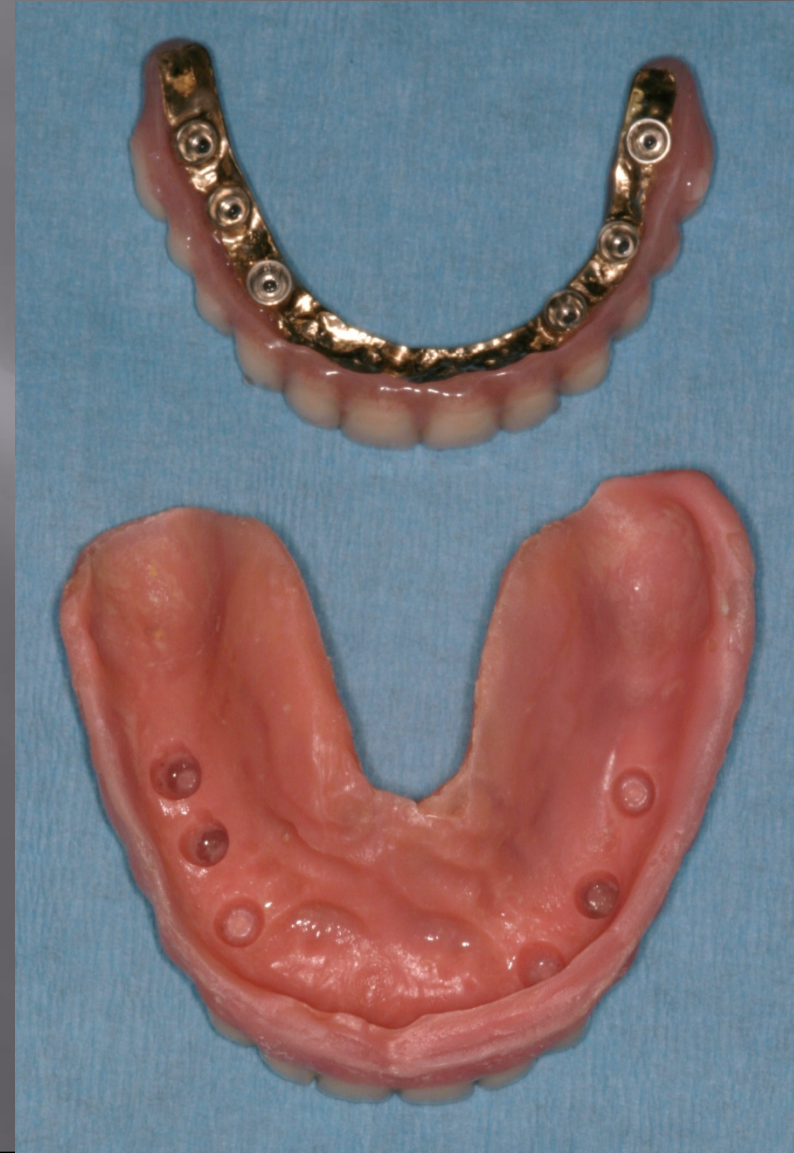

# Lower Fixed Implants done in 2006

## Picture Tells The Whole Story of Happy Life





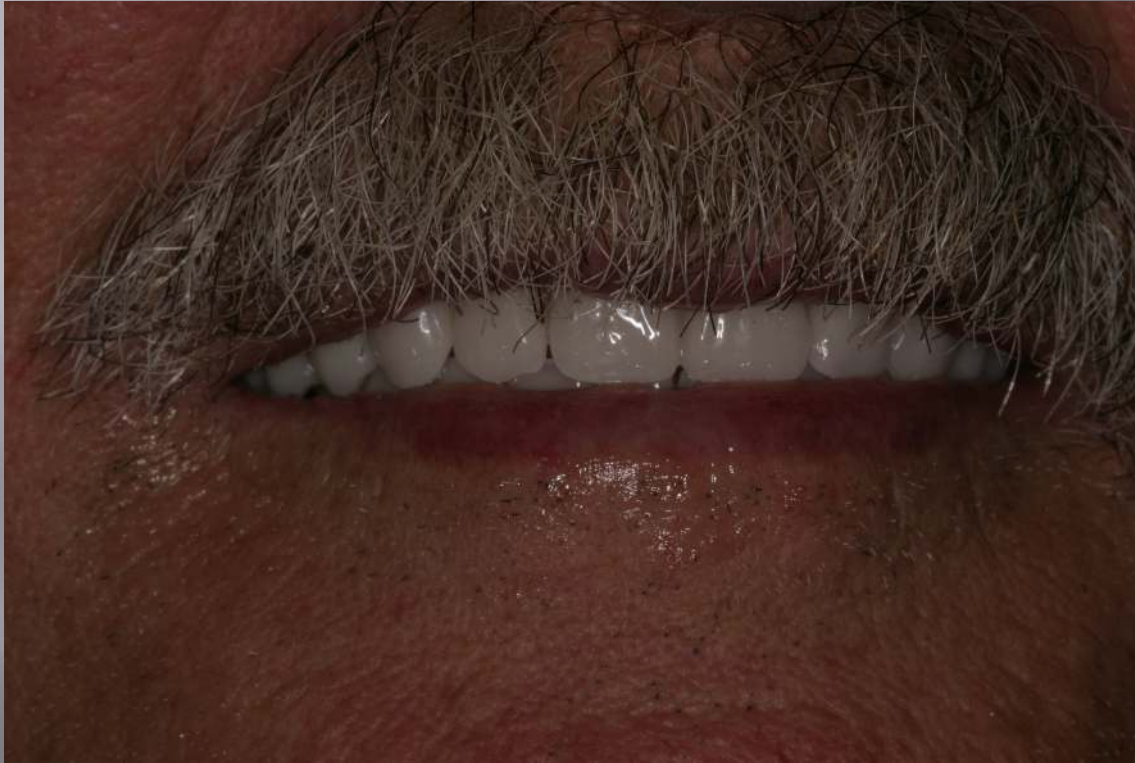

**Fixed and Removable Combination With  
SPARK EROSION PROSTHESIS**

# Fixed Upper Bridge

**Was Unable to eat  
and chew before.**

**Lower Natural Teeth.**

**Upper Spark Erosion  
Bridge On  
IMPLANTS**





# Happy 40<sup>th</sup> Anniversary Gift To Himself

## Spark Erosion Upper Implant Restoration





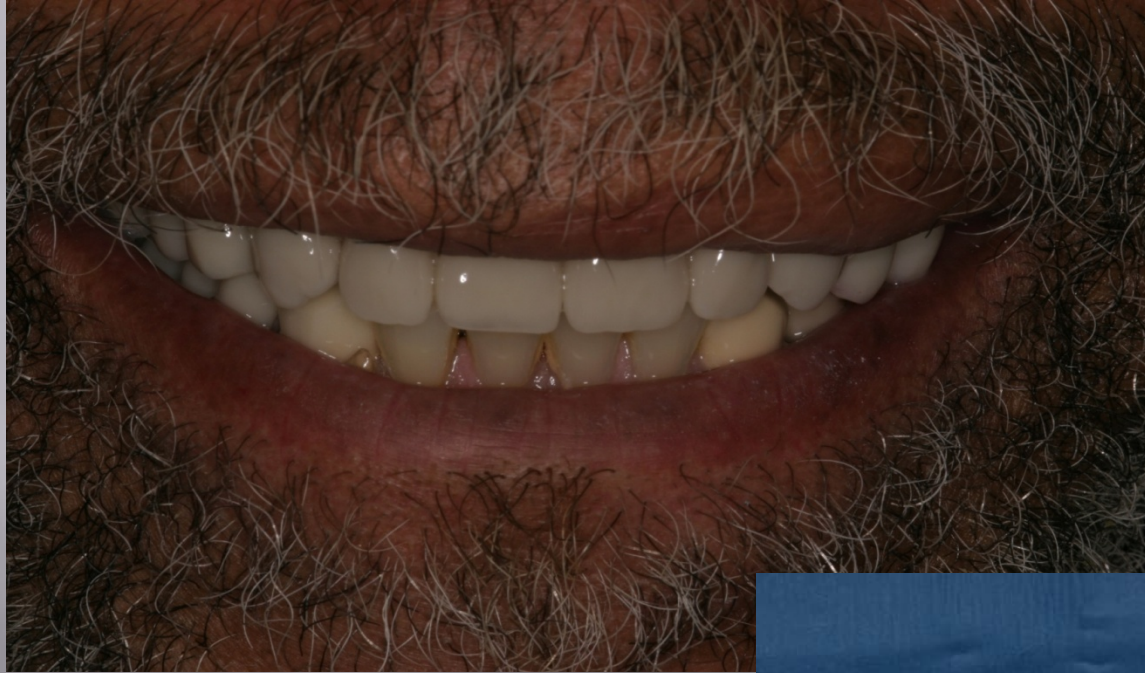

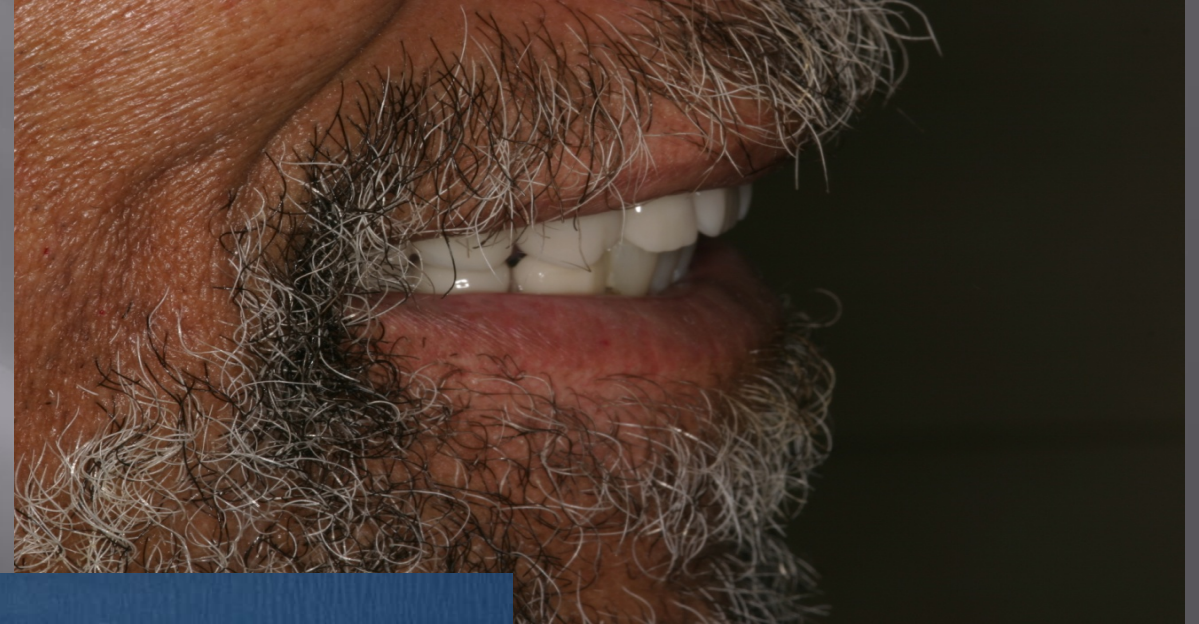

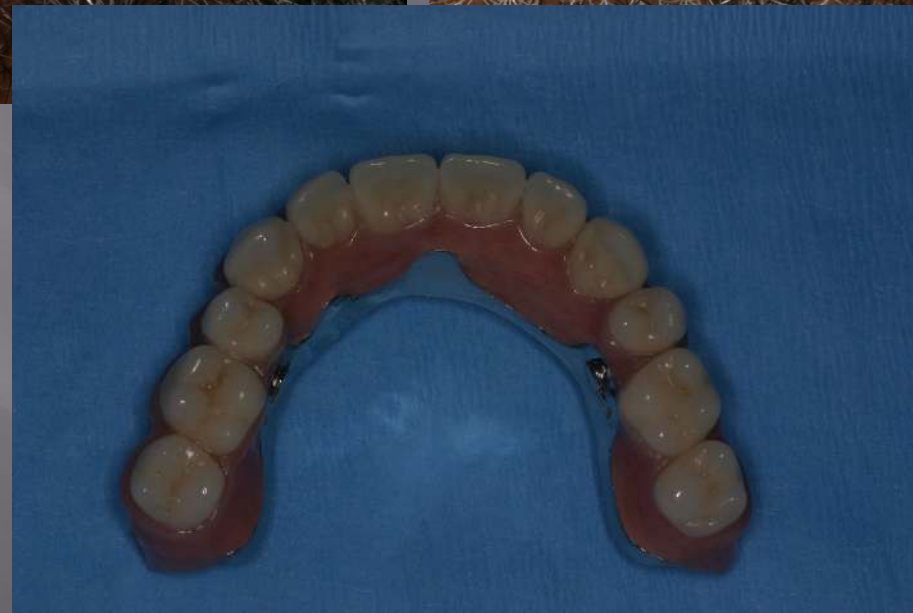

# Spark Erosion in the Mouth



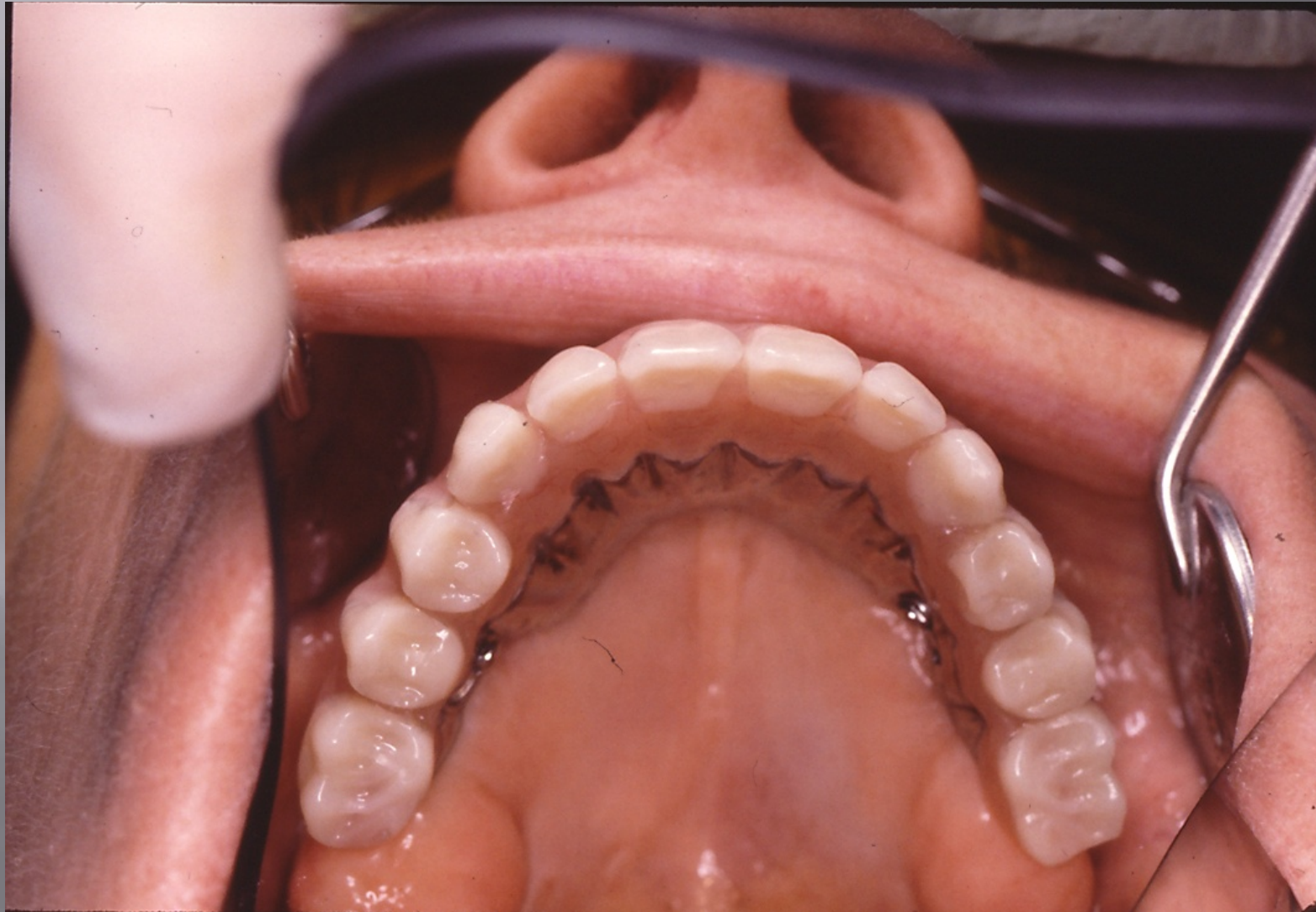

# **School Teacher**

## **More secured and Confident in Presentation**





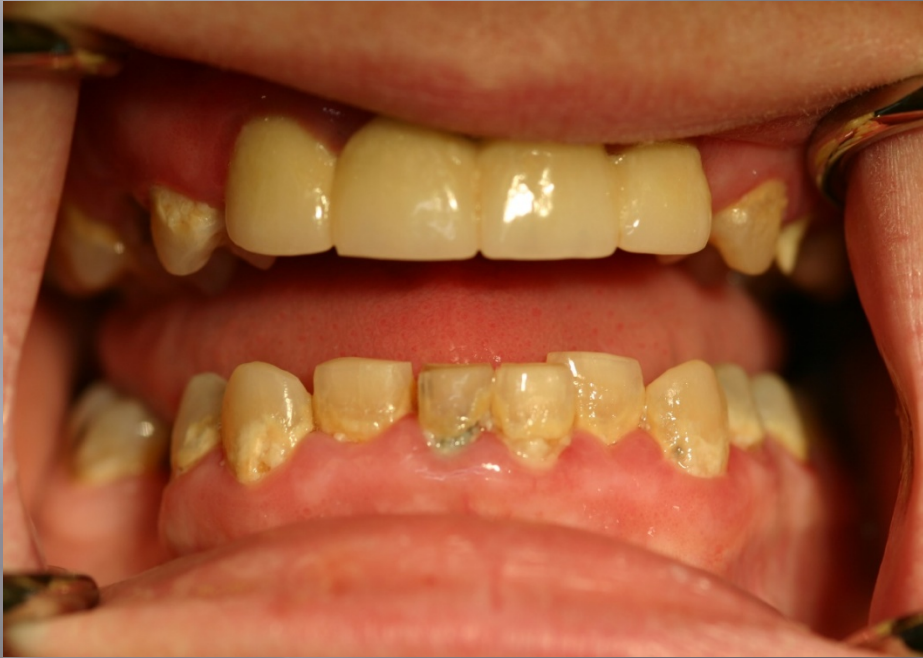

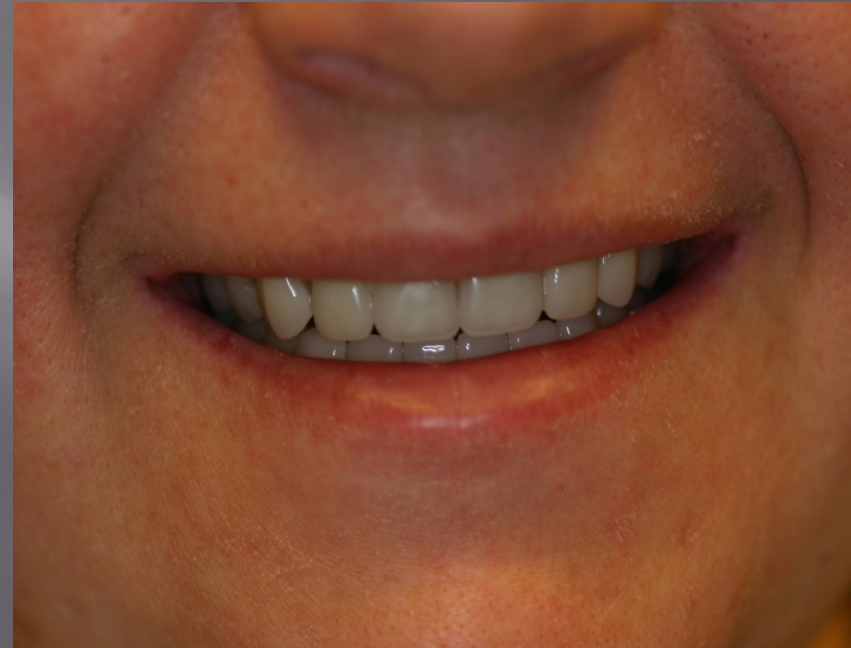

# Implants Changed Her Whole Lifestyle





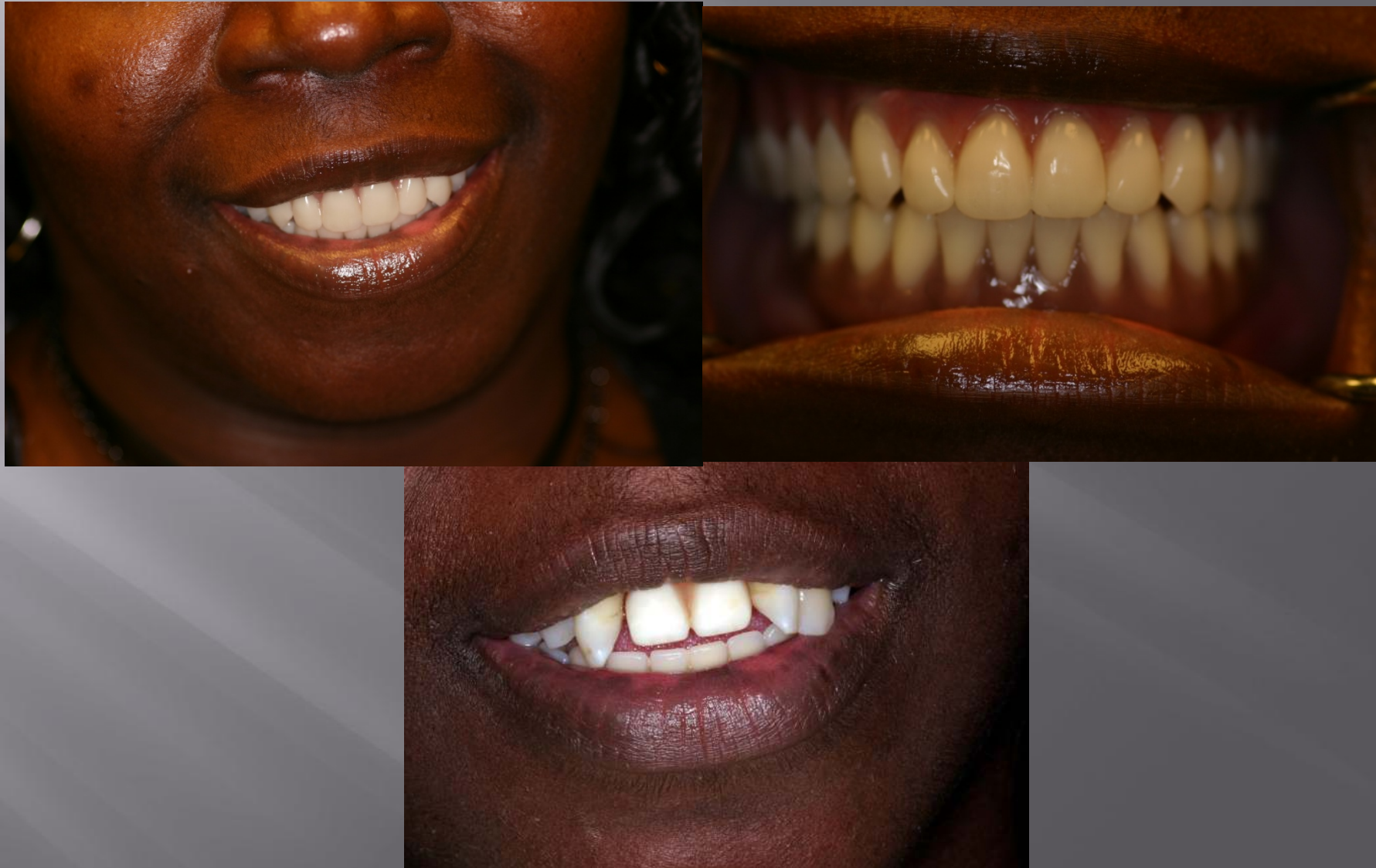

# Implants Changed Total Outlook of Life



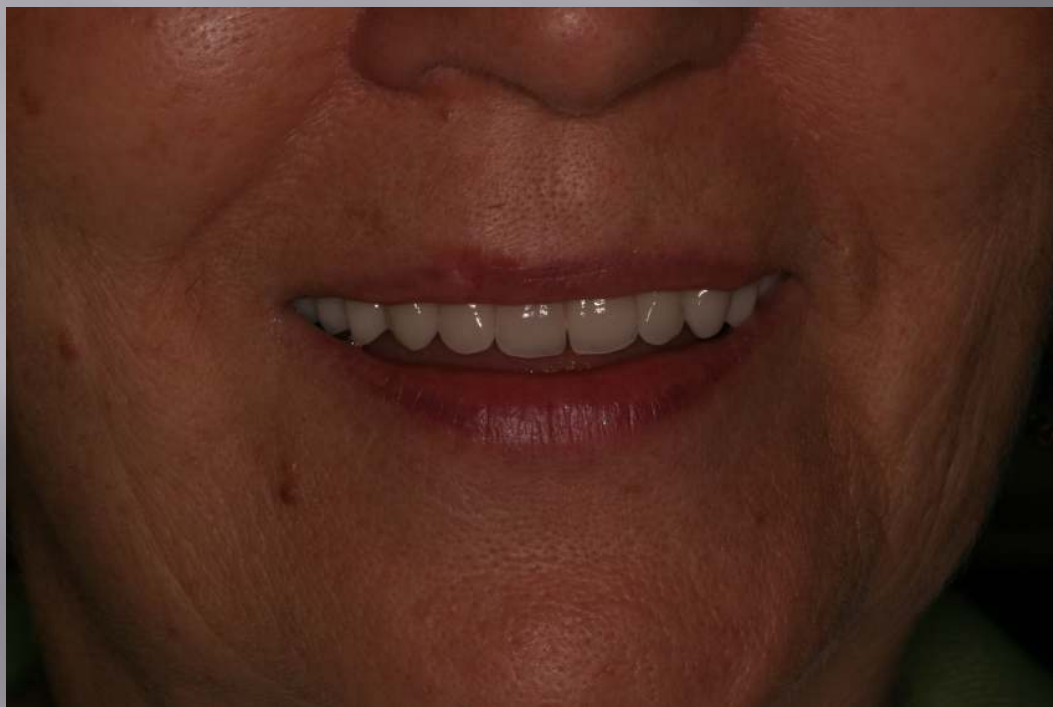

**Open Palate No Plastic Enjoy Full Taste and  
Function  
Upper Fixed Implant Bridge**





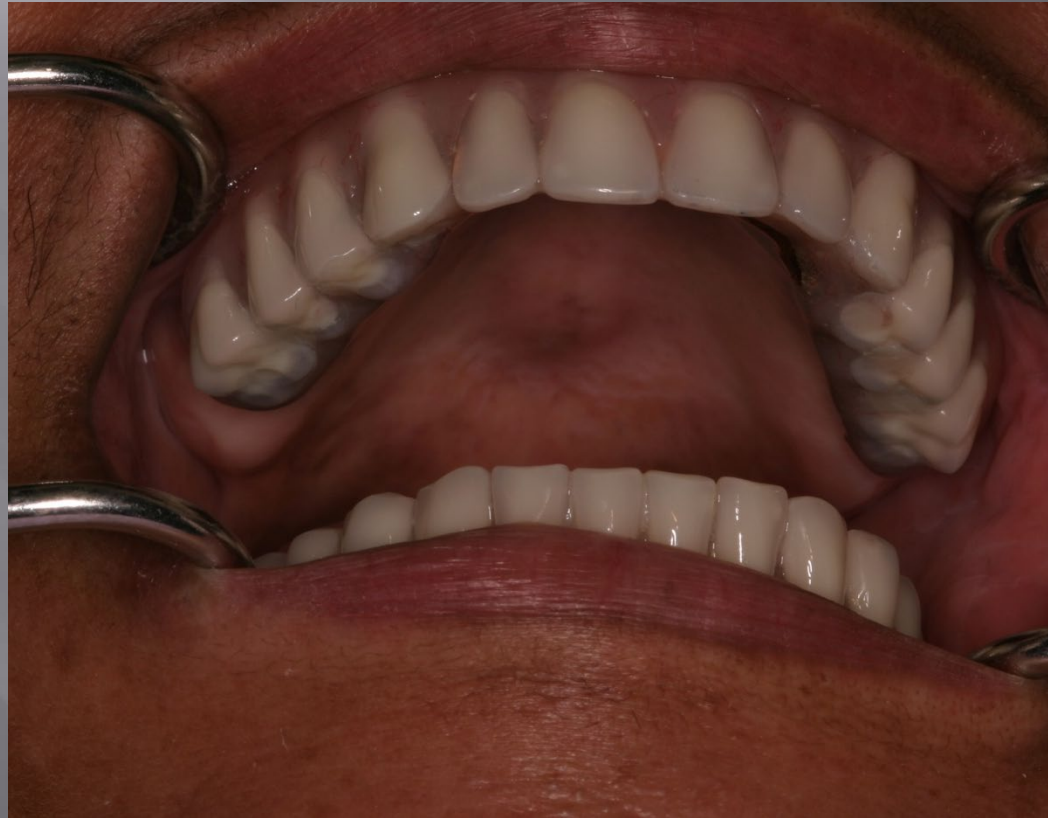

# Combination of Crowns and Implants

